

2.2.7 Viral Hemorrhagic Septicemia

William N. Batts¹, Jan Lovy², Rodman G. Getchell³, Mohamed Faisal⁴, Isaac Standish⁵, Janet V. Warg⁶, Nicholas B. D. Phelps⁷, Gavin Glenney⁸, and James R. Winton¹

¹USGS Western Fisheries Research Center
6505 NE 65th Street, Seattle, WA 98115
bbatts@usgs.gov

²N.J. Division of Fish and Wildlife, Office of Health and Forensics
605 Pequest Road Oxford, NJ 07863
Jan.Lovy@dep.nj.gov

³Cornell University, College of Veterinary Medicine, Aquatic Animal Health Program
930 Campus Road, Ithaca, New York 14853
rgg4@cornell.edu

⁴College of Veterinary Medicine, Michigan State University
1129 Farm Lane, East Lansing, Michigan 48824
Faisal@msu.edu

⁵USFWS Midwest Fisheries Center, La Crosse Fish Health Center
555 Lester Ave. Onalaska WI 54650
Sirisaac_standish@fws.gov

⁶USDA, National Veterinary Services Laboratories
1920 Dayton Ave. Ames, IA 50010
Janet.v.warg@usda.gov

⁷University of Minnesota, Department of Fisheries, Wildlife and Conservation Biology
2003 Upper Buford Circle St. Paul, MN 55108
Phelp083@umn.edu

⁸USFWS, Northeast Fishery Center
308 Washington Ave. Lamar, PA 16848
Gavin_glenney@usfws.gov

This is a revision of Batts, W.N. and Winton, J.R. 2014. Viral hemorrhagic septicemia. In AFS-FHS (American Fisheries Society-Fish Health Section). FHS Blue Book: suggested procedures for the detection and identification of certain finfish and shellfish pathogens, 2014 edition. AFS-FHS, Bethesda, Maryland.

A. Name of Disease and Etiological Agent

Viral hemorrhagic septicemia (VHS) is one of the most important viral diseases of finfish worldwide. In the past, VHS was thought to affect mainly Rainbow Trout, *Oncorhynchus mykiss*, reared at freshwater facilities in Western Europe where it was known by various names including Egtved disease and infectious kidney swelling and liver degeneration (Wolf 1988). Today, VHS is known as a cause of mortality in cultured and wild fish in freshwater and marine environments in several regions of the northern hemisphere (Meyers and Winton 1995; Marty et al. 1998; Dixon 1999; Smail 1999; Takano et al. 2001; Marty et al. 2003; Skall et al. 2005b; Elsayed et al. 2006; Gagné et al. 2007; Lumsden et al. 2007; Kim and Faisal 2011). Viral hemorrhagic septicemia is caused by infection with viral hemorrhagic septicemia virus (VHSV); VHSV is assigned to the order *Mononegavirales*, family *Rhabdoviridae*, genus *Novirhabdovirus* and species *Piscine novirhabdovirus* (Walker et al. 2018). The VHSV genome is comprised of 11,158 bases and six genes, including nucleoprotein (N), phosphoprotein (P), matrix protein (M), glycoprotein (G), nonstructural viral protein (Nv) and polymerase (L), arranged in the order 3' – N – P – M – G – Nv – L – 5' (Schütze et al. 1999).

B. Known Geographical Range and Host Species of the Disease

1. Geographical Range

Viral hemorrhagic septicemia virus is endemic among marine and freshwater fish in temperate climates of the northern hemisphere, including Western Europe, North America and Eastern Asia (Escobar et al. 2018). Countries or regions where VHSV has been isolated from natural or experimental infections of fish using cell culture methods and confirmed by serological or molecular assays are listed in Table 1.

Nucleotide sequence analysis of the N- and G-genes has revealed the presence of four main genotypes (I – IV) (Snow et al. 1999; Einer-Jensen et al. 2004) (Table 1). Genotypes I – III occur predominantly within Europe and genotype IV occurs in North America, South Korea, Japan, and Iceland. The order of genotypes reflects their discovery and naming and does not imply the sequential spread of the virus. Numerous hypotheses have been raised on the sequential spread of the virus through the northern hemisphere (Einer-Jensen et al. 2004; Studer and Janies 2011; Pierce and Stepien 2012; He et al. 2014).

Genotype I: This genotype is best known for causing mortality in freshwater-reared Rainbow Trout in Europe. Molecular genetic data suggest that this genotype originated from wild marine fish in Europe with several host species jumps before adaptation to Rainbow Trout (Einer-Jensen et al. 2004). This genotype is divided into six sublineages including Ia-1, Ia-2, Ib, Ic, Id & Ie, and the sublineages correspond with sequence differences in the virus from fish in specific geographic regions within Europe (Kahns et al. 2012). Genotype I infections occur in freshwater trout, Northern Pike, *Esox lucius*, and Largemouth Bass, *Micropterus salmoides*, and in a variety of wild marine fish from Europe. A single Ib isolate was found in Japan and thought to have been a foreign introduction (Nishizawa et al. 2002).

Genotype II: Isolated from wild marine fish from the Baltic Sea (Einer-Jensen et al. 2004).

Genotype III: Isolated from wild marine fish from Scottish waters, the Skagerrak Strait near Norway, and from Greenland halibut, *Reinhardtius hippoglossoides*, caught at the Flemish Cap, a fishing ground in the North Atlantic Ocean near Newfoundland. This genotype is also associated with mortality in Turbot farms in the British Isles and marine-raised Rainbow Trout in Norway and Finland (Snow et al. 1999; Einer-Jensen et al. 2004; Lopez-Vazquez et al. 2006; Raja-Halli et al. 2006; Dale

et al. 2009; Ito et al. 2016). In the Shetland Islands in Scotland, this genotype caused mortality in various wrasse spp. used as cleaner fish in a fish farm (Munro et al. 2015).

Genotype IV: Isolated mainly from wild marine fish from the Pacific northwest coastal area of North America with occasional spill over into domestic production, wild marine fish from the Atlantic coastal area, and from freshwater fish from the Great Lakes region of North America. Four sublineages occur. Genotype IVa was originally found in wild marine fish in the Pacific northwestern coast of North America, in Asia (Nishizawa et al. 2002), in Atlantic herring in 2003 (Elsayed et al. 2006) and most recently in Atlantic Canada (CFIA 2016). In the Pacific Northwest, Pacific Herring, *Clupea pallasii*, are a common and highly susceptible host species (Hershberger et al. 2016), with occasional spill over to net-pen farmed Atlantic Salmon, *Salmo salar* (Traxler et al. 1995). Atlantic Salmon may show similar clinical signs as other susceptible species, though are less severely affected and often show little to no signs of disease (Lovy et al. 2013). In Japan and Korea, genotype IVa occurs in wild and farmed Japanese Flounder, *Paralichthys olivaceus* (Kim et al. 2009). Sublineage IVb occurs in freshwater fish from the Great Lakes (Elsayed et al. 2006). Two other sublineages occur in the North Atlantic Ocean, including IVc in estuarine fish from Atlantic Canada (Gagné et al. 2007), and IVd from wild and farmed Lumpfish, *Cyclopterus lumpus*, from Iceland (Guðmundsdóttir et al. 2019).

2. Host Species

Over 100 species of freshwater and marine fish have been reported to be naturally or experimentally susceptible to VHSV (Tables 1 and 2). Various species of freshwater turtles have been shown to harbor the virus in internal organs up to 20 days after feeding on fish experimentally infected with VHSV, suggesting that turtles may be vectors of the virus (Goodwin and Merry 2011a). In addition, invertebrates including leech *Myzobdella lugubris*, amphipod *Diporeia* spp., and cladoceran *Moina macrocopa* have been found to harbor the virus (Faisal and Schulz 2009; Faisal and Winters 2011; Ito and Olesen 2017), but their role in pathogen transmission has not been established. While large outbreaks of disease associated with high mortality have occurred in aquaculture facilities and in some populations of wild fish, VHSV has also been isolated from fish that appeared normal.

C. Epizootiology

VHSV is largely believed to be a virus of marine origin. All genotypes have been isolated from marine fish, whereas to date only genotype I in Europe and IVb from the Great Lakes occurs in fish in a freshwater environment. The virus is more stable in freshwater compared to seawater, remaining infective for up to 13 days in freshwater compared to only 4 days in seawater at 15°C (Hawley and Garver 2008). VHSV is readily transmissible to susceptible fish of all ages. The main portal of entry is believed to be the epithelial tissues of the gills or skin, especially at the base of the fins (Harmache et al. 2006). Disease outbreaks are typically seen at water temperatures from 9-12°C, while chronic fish losses resulting in large-scale mortality may occur at lower temperatures up to 5°C. As temperature increases, mortality and the proportion of virus carriers decreases. At temperatures above 15°C, mortality from VHS is typically low (Goodwin and Merry 2011b). Infected fish mount a strong antibody response in survivors of epizootics (Millard and Faisal 2012a; 2012b; Faisal et al. 2019). A neurologic form of disease may develop (Ghittino 1965). Persistence of VHS genotype I has been demonstrated in brain of Rainbow Trout over 1 year after infection (Neukirch 1986) and in genotype IVa for at least 224 days in Pacific Herring following infection (Hershberger et al. 2010). Further, in a natural epizootic of VHS genotype IVa in laboratory-held Pacific Herring, chronic neurological disease manifested following an episode of acute disease (Lovy et al. 2012).

2.2.7 Viral Hemorrhagic Septicemia - 4

Table 1. Natural Host*, Genotype, and Geographic Range of Viral Hemorrhagic Septicemia Virus.

Genotype	Common name	Scientific name	Geographic location	Reference
Ia IVa	Atlantic Salmon	<i>Salmo salar</i>	Spain; Pacific Coast - North America	Jimenez de la Fuente et al. 1988; Traxler et al. 1995
Ia Ib IVc	Brown Trout	<i>Salmo trutta</i>	Western Europe; Atlantic Coast - North America	de Kinkelin & Le Berre 1977; Thierry et al. 2002; Gagné et al. 2005
Ia	Grayling	<i>Thymallus thymallus</i>	Switzerland; Italy	Meier & Wahli 1988; Cieslak et al. 2016
Ia, IVb	Lake Trout	<i>Salvelinus namaycush</i>	Immersion challenge; Inland Lakes - North America	Dorson et al. 1991; Thompson et al. 2011
Ia IVb	Largemouth Bass	<i>Micropterus salmoides</i>	France; Great Lakes - North America	de Kinkelin et al. 1999; Thierry et al. 2002; Faisal et al. 2012
Ia	Marble Trout	<i>Salmo marmoratus</i>	Slovenia	Pascoli et al. 2015
Ia IVb	Northern Pike	<i>Esox lucius</i>	Western Europe; Great Lakes - North America	Meier & Jorgensen 1979; Thompson et al. 2011
Ia-Ie II III IVb	Rainbow Trout	<i>Oncorhynchus mykiss</i>	Europe (most countries); Northeastern US	Wolf 1988; Skall et al. 2005b; Dale et al. 2009; Thompson et al. 2011; Schönherz et al. 2018
Ia	Whitefish	<i>Coregonus lavaretus</i>	Switzerland; Germany	Meier et al. 1994 Cieslak et al. 2016
Ib III	Atlantic Cod	<i>Gadus morhua</i>	Baltic Sea; North Sea; North Atlantic	Jensen et al. 1979; Mortensen et al. 1999; Smail 2000; King et al. 2001
Ib II III IVa	Atlantic Herring	<i>Clupea harengus</i>	Baltic Sea; English Channel; Kattegat; Skagerrak, North Sea; Japan; Maine; Atlantic Canada	Dixon et al. 1997; Mortensen et al. 1999; King et al. 2001; Nishizawa et al. 2002; Elsayed et al. 2006; CFIA 2016
Ib III	Blue Whiting	<i>Micromesistius poutassou</i>	North Sea	Mortensen et al. 1999; Cieslak et al. 2016
Ib	Common Dab	<i>Limanda limanda</i>	Kattegat; Baltic Sea	Skall et al. 2005a
Ib	European Flounder	<i>Platichthys flesus</i>	Baltic Sea	Skall et al. 2005a
Ib	European Plaice	<i>Pleuronectes platessa</i>	Skagerrak; Kattegat	Skall et al. 2005a
Ib II	European Sprat	<i>Sprattus sprattus</i>	Baltic Sea	Mortensen et al. 1999; Schönherz et al. 2018
Ib IVa	Japanese (Olive) Flounder	<i>Paralichthys olivaceus</i>	Japan; Korea	Takano et al. 2000, 2001; Nishizawa et al. 2002; Kim et al. 2009
Ib	Sand Goby	<i>Pomatoschistus minutus</i>	Baltic Sea	Skall et al. 2005a
Ib Ie III	Turbot	<i>Scophthalmus maximus</i> <i>Psetta maxima</i>	Germany; Gigha (Scotland); Ireland; Black Sea (Turkey)	Schlotfeldt et al. 1991; Ross et al. 1994; Nishizawa et al. 2006; Schönherz et al. 2018

2.2.7 Viral Hemorrhagic Septicemia - 5

Ie	Anchovy	<i>Engraulis encrasicolus</i>	Black Sea	Ogut & Altuntas 2014a
Ie	Mediterranean Horse Mackerel	<i>Trachurus mediterraneus</i> ^[17] _[SEP]	Black Sea	Ogut & Altuntas 2014a
Ie	Pilchard	<i>Sardina pilchardus</i>	Black Sea	Ogut & Altuntas 2014a
Ie	Pontic Shad	<i>Alosa immaculata</i>	Black Sea	Ogut & Altuntas 2014a
Ie	Red Mullet	<i>Mullus barbatus</i>	Black Sea	Ogut & Altuntas 2014a
Ie, IVb	Round Goby	<i>Neogobius melanostomus</i>	Great Lakes - North America; Black Sea	Groocock et al. 2007; Ogut & Altuntas 2014a
Ie	Stargazer	<i>Uranoscopus scaber</i>	Black Sea	Ogut & Altuntas 2014a
Ie	Thornback Ray	<i>Raja clavata</i>	Black Sea	Ogut & Altuntas 2014a
Ie	Three-bearded Rockling	<i>Gaidropsarus vulgaris</i>	Black Sea	Ogut & Altuntas 2014a
Ie III	Whiting	<i>Merlangius merlangus</i>	Black Sea North Sea	Ogut & Altuntas 2014a Mortensen et al. 1999; King et al. 2001
II	River Lamprey	<i>Lampetra fluviatilis</i>	Finland	Gadd et al. 2010; Schönherz et al. 2018
III	Ballan Wrasse	<i>Labrus bergylta</i>	Aquaculture facility	Munro et al. 2015
III	Corkwing Wrasse	<i>Symphodus melops</i>	Aquaculture facility	Munro et al. 2015
III	Cuckoo Wrasse	<i>Labrus mixtus</i>	Aquaculture facility	Munro et al. 2015
III	Goldsinny Wrasse	<i>Ctenolabrus rupestris</i>	Aquaculture facility	Munro et al. 2015
III	Norway Pout	<i>Trisopterus esmarkii</i>	North Sea; North Atlantic; Skagerrak	Mortensen et al. 1999; King et al. 2001
III	Rock Cook Wrasse	<i>Centrolabrus exoletus</i>	Aquaculture facility	Munro et al. 2015
III	Senegalese Sole	<i>Solea senegalensis</i>	Experimental	Vazquez et al 2016
IVa IVb	Chinook Salmon	<i>Oncorhynchus tshawytscha</i>	Pacific Coast; Great Lakes - North America	Winton et al. 1991; Faisal et al. 2012
IVa	Coho Salmon	<i>Oncorhynchus kisutch</i>	Pacific Coast - North America	Winton et al. 1991
IVa	Eulachon	<i>Thaleichthys pacificus</i>	Pacific Coast - North America	Hedrick et al. 2003
IVa	Pacific Cod	<i>Gadus macrocephalus</i>	Pacific Coast - North America	Meyers et al. 1992
IVa	Pacific Herring	<i>Clupea pallasii</i>	Pacific Coast - North America	Meyers et al. 1994; Kocan et al. 2001
IVa	Pacific Mackerel	<i>Scomber japonicus</i>	Pacific Coast - North America	Hedrick et al. 2003
IVa	Pacific Sand Lance	<i>Ammodytes hexapterus</i>	Pacific Coast - North America	Kocan et al. 2001
IVa	Pacific Sardine (Pilchard)	<i>Sardinops sagax</i>	Pacific Coast - North America	Hedrick et al. 2003
IVa	Shiner Perch	<i>Cymatogaster aggregata</i>	Pacific Coast - North America	Hedrick et al. 2003
IVa	Steelhead	<i>Oncorhynchus mykiss</i>	Pacific Coast - North America	Winton et al. 1991
IVa	Zebrafish	<i>Danio rerio</i>	Immersion challenge	Novoa et al. 2006; Cuong & Thoa. 2020
IVb	Black Crappie	<i>Pomoxis nigromaculatus</i>	Great Lakes - North America	Faisal et al. 2012
IVb	Bluntnose Minnow	<i>Pimephales notatus</i>	Great Lakes - North America	USDA-APHIS 2008
IVb	Bluegill	<i>Lepomis macrochirus</i>	Great Lakes - North America	Faisal et al. 2012
IVb	Brown Bullhead	<i>Ameiurus nebulosis</i>	Great Lakes - North America	Thompson et al. 2011
IVb	Emerald Shiner	<i>Notropis atherinoides</i>	Great Lakes - North America	Thompson et al. 2011; Boonthai et al. 2018
IVb	Fathead Minnow	<i>Pimephales promelas</i>	Great Lakes - North America	Al-Hussiney et al. 2010
IVb	Freshwater Drum	<i>Aplodinotus grunniens</i>	Great Lakes - North America	Lumsden et al. 2007; Faisal et al. 2012
IVb	Gizzard Shad	<i>Dorosoma cepedianum</i>	Great Lakes - North America	Thompson et al. 2011
IVb	Lake Cisco	<i>Coregonus artedii</i>	Great Lakes - North America	Thompson et al. 2011; Weeks et al. 2011
IVb	Lake Whitefish	<i>Coregonus clupeaformis</i>	Great Lakes - North America	Faisal et al. 2012
IVb	Muskellunge	<i>Esox masquinongy</i>	Great Lakes - North America	Elsayed et al. 2006

2.2.7 Viral Hemorrhagic Septicemia - 6

IVb	Pumpkinseed	<i>Lepomis gibbosus</i>	Great Lakes - North America	Faisal et al. 2012
IVb	Rock Bass	<i>Ambloplites rupestris</i>	Great Lakes - North America	Faisal et al. 2012
IVb	Smallmouth Bass	<i>Micropterus dolomieu</i>	Great Lakes - North America	Faisal et al. 2012
IVb	Spottail Shiner	<i>Notropis hudsonius</i>	Great Lakes - North America	Kim & Faisal 2011
IVb	Walleye	<i>Sander vitreus</i>	Great Lakes - North America	Thompson et al. 2011
IVb	White Bass	<i>Morone chrysops</i>	Great Lakes - North America	Thompson et al. 2011
IVb	White Perch	<i>Morone americana</i>	Great Lakes - North America	Thompson et al. 2011
IVb	Yellow Perch	<i>Perca flavescens</i>	Great Lakes - North America	Kane-Sutton et al. 2009
IVc	Mummichog	<i>Fundulus heteroclitus</i>	Atlantic Coast - North America	Olivier 2002
IVc	Striped Bass	<i>Morone saxatilis</i>	Atlantic Coast - North America	Gagne et al. 2007
IVc	Threespine Stickleback	<i>Gasterosteus aculeatus</i>	Pacific Coast & Atlantic Coast - North America	Kent et al. 1998; Olivier 2002
IVd	Lumpfish	<i>Cyclopterus lumpus</i>	Iceland	Guðmundsdóttir et al. 2019

*Host species listed as susceptible are based on OIE criteria (link below).

<https://www.oie.int/index.php?id=171&L=0&htmfile=chapitre_criteria_species.htm>

Table 2. Host species* with incomplete evidence for susceptibility, Genotype, and Geographic Range of Viral Hemorrhagic Septicemia Virus.

Genotype	Common name	Scientific name	Geographic location	Reference
Ia	Arctic Char	<i>Salvelinus alpinus</i>	Immersion challenge	Dorson et al. 1991
Ia	Rainbow Trout hybrids	<i>Oncorhynchus mykiss</i>	Immersion challenge	Dorson et al. 1991
Ib	Four-bearded Rockling	<i>Rhinonemus cimbrius</i>	Baltic Sea	Mortensen et al. 1999; Cieslak et al. 2016
Ib	Japanese Sand Lance	<i>Ammodytes personatus</i>	Japan	Watanabe et al. 2002
Ib	Mebaru (Black Rockfish)	<i>Sebastes inermis</i>	Japan	Isshiki et al. 2003
Ib	Oblong Rockfish	<i>Sebastes oblongus</i>	Japan	Isshiki et al. 2010
Ib	Rock Gunnel	<i>Pholis gunnellus</i>	Sweden	Schönherz et al. 2018
Ib	Silvery Pout	<i>Gadiculus argenteus</i>	Norway	Sandlund et al. 2014
Ie	Black Scorpionfish	<i>Scorpaena porcus</i>	Black Sea	Ogut & Altuntas 2014a
Ie	Brook Trout	<i>Salvelinus fontinalis</i>	Poland	Ogut & Altuntas 2011
Ie	European Seabass	<i>Dicentrarchus labrax</i>	Black Sea	Ogut & Altuntas 2014b ^[1]
Ie	Garfish	<i>Belone belone</i>	Black Sea	Ogut & Altuntas 2014a
III	Atlantic Halibut	<i>Hippoglossus hippoglossus</i>	Immersion, cohabitation	Bowden 2003
III	European Eel	<i>Anguilla anguilla</i>	France; Germany	Castric et al. 1992; Cieslak et al. 2016
III	Gray Gurnard	<i>Eutrigla gurnardus</i>	North Sea	Wallace et al. 2015
III	Greenland Halibut	<i>Reinhardtius hippoglossoides</i>	Flemish Cap - North Atlantic	Dopazo et al. 2002
III	Haddock	<i>Melanogrammus aeglefinus</i>	North Sea	Smail 2000
III	Lesser Argentine	<i>Argentina sphyraena</i>	North Sea	Mortensen et al. 1999
III	Poor Cod	<i>Trisopterus minutus</i>	North Atlantic	King et al. 2001
IVa	Armoured Cusk	<i>Hoplobrotula armata</i>	South Korea	Lee et al. 2007
IVa	Claudy Catshark	<i>Scyliorhinus torazame</i>	South Korea	Lee et al. 2007
IVa	Cubed Snailfish	<i>Liparis tessellatus</i>	South Korea	Lee et al. 2007
IVa	English Sole	<i>Parophrys vetula</i>	Pacific Coast - North America	Hershberger et al. 1999

2.2.7 Viral Hemorrhagic Septicemia - 7

IVa	Flathead Grey Mullet	<i>Mugil cephalus</i>	South Korea	Lee et al. 2007
IVa	Izu Scorpionfish	<i>Scorpaena izensis</i>	South Korea	Lee et al. 2007
IVa	Largehead Hairtail	<i>Trichiurus lepturus</i>	South Korea	Lee et al. 2007
IVa	Marine Medaka	<i>Oryzias dancena</i>	South Korea	Kim et al. 2013
IVa	Pacific Hake	<i>Merluccius productus</i>	Pacific Coast - North America	Meyers et al. 1999
IVa	Pacific Tomcod	<i>Microgadus proximus</i>	Pacific Coast - North America	Meyers et al. 1999
IVa	Sablefish (Black Cod)	<i>Anoplopoma fimbria</i>	Pacific Coast - North America	Hedrick et al. 2003
IVa	Silver Pomfret	<i>Pampus argenteus</i>	South Korea	Lee et al. 2007
IVa	Surf Smelt	<i>Hypomesus pretiosus</i>	Pacific Coast - North America	Hedrick et al. 2003
IVa	Tube-Snout	<i>Aulorhynchus flavidus</i>	Pacific Coast - North America	Traxler et al. 1995
IVa	Walleye Pollock	<i>Theragra chalcogramma</i>	Pacific Coast - North America	Meyers et al. 1999
IVa	Yellow Croaker	<i>Larimichthys polyactis</i>	South Korea	Lee et al. 2007
IVb	Banded Killifish	<i>Fundulus diaphanus</i>	Great Lakes - North America	Bain et al. 2010
IVb	Burbot	<i>Lota lota</i>	Great Lakes - North America	Thompson et al. 2011
IVb	Channel Catfish	<i>Ictalurus punctatus</i>	Great Lakes - North America	Thompson et al. 2011
IVb	Common Carp	<i>Cyprinus carpio</i>	Inland Lakes - North America	Thompson et al. 2011
IVb	Golden Shiner	<i>Notemigonus crysoleucas</i>	Immersion challenge	Cornwell et al. 2013
IVb	Japanese Fluvial Sculpin	<i>Cottus pollux</i>	Japan	Ito & Olesen 2013
IVb	Japanese Rice Fish	<i>Oryzias latipes</i>	Japan	Ito & Olesen 2013
IVb	Sea Lamprey	<i>Petromyzon marinus</i>	Great Lakes - North America	Thompson et al. 2011
IVb	Shorthead Redhorse Sucker	<i>Moxostoma macrolepidotum</i>	Great Lakes - North America	Faisal et al. 2012
IVb	Silver Redhorse Sucker	<i>Moxostoma anisurum</i>	Great Lakes - North America	Faisal et al. 2012
IVb	Tiger Muskellunge	<i>Esox lucius</i> X _{SEP} ¹ E. <i>masquinongy</i> hybrids	Feeding infected minnows	Getchell et al. 2013
IVb	Trout-perch	<i>Percopsis omiscomaycus</i>	Great Lakes - North America	Thompson et al. 2011
IVb	White Crappie	<i>Pomoxis annularis</i>	Great Lakes - North America	Al-Hussinee et al. 2011
IVb	Yoshinobori	<i>Rhinogobius</i> sp.	Japan	Ito & Olesen 2013
IVb	Piscicolid leech	<i>Myzobdella lugubris</i>	Great Lakes - North America	Faisal & Schulz 2009
IVb	Amphipods	<i>Diporeia</i> sp.	Great Lakes - North America	Faisal & Winters 2012

*These host species have incomplete evidence for susceptibility. If there is incomplete evidence to demonstrate susceptibility of a species, the [Competent Authority](#) should, prior to the implementation of any import health measures for the species, undertake a [risk assessment](#) for the [pathogenic agent](#) under consideration, in accordance with the recommendations in OIE Chapter [2.1](#).

D. Disease Signs

1. Behavioral Signs Associated with the Disease

A variety of clinical signs may be apparent in infected fish (Wolf 1988; Smail 1999; Brudeseth et al. 2005; Lumsden et al. 2007; Kim and Faisal 2010). Some fish can show profound clinical manifestation whereas others appear to be nearly normal. Fish may be lethargic or hyperactive during acute disease. Neurologic behavioral signs, more common in chronic disease, may include corkscrew or irregular swimming behavior.

2. External Gross Signs

External clinical signs of disease include hemorrhage in the skin, base of the fins, eyes and gills (Figure 1), exophthalmia, abdominal distention, darkened coloration and anemia. Severely pale gills as a result of anemia is often seen in freshwater fish from the Great Lakes infected with genotype IVb (Figure 2). In chronic or neurologic manifestation, most of these disease signs may be absent while dark dorsal coloration may be the only external gross sign.



Figure 1. External disease signs of VHSV genotype IVa in Pacific Herring. Gross signs include (A) hemorrhage at the base of the fins, (B) hyperemia, particularly around the head, and (C) skin hemorrhages.

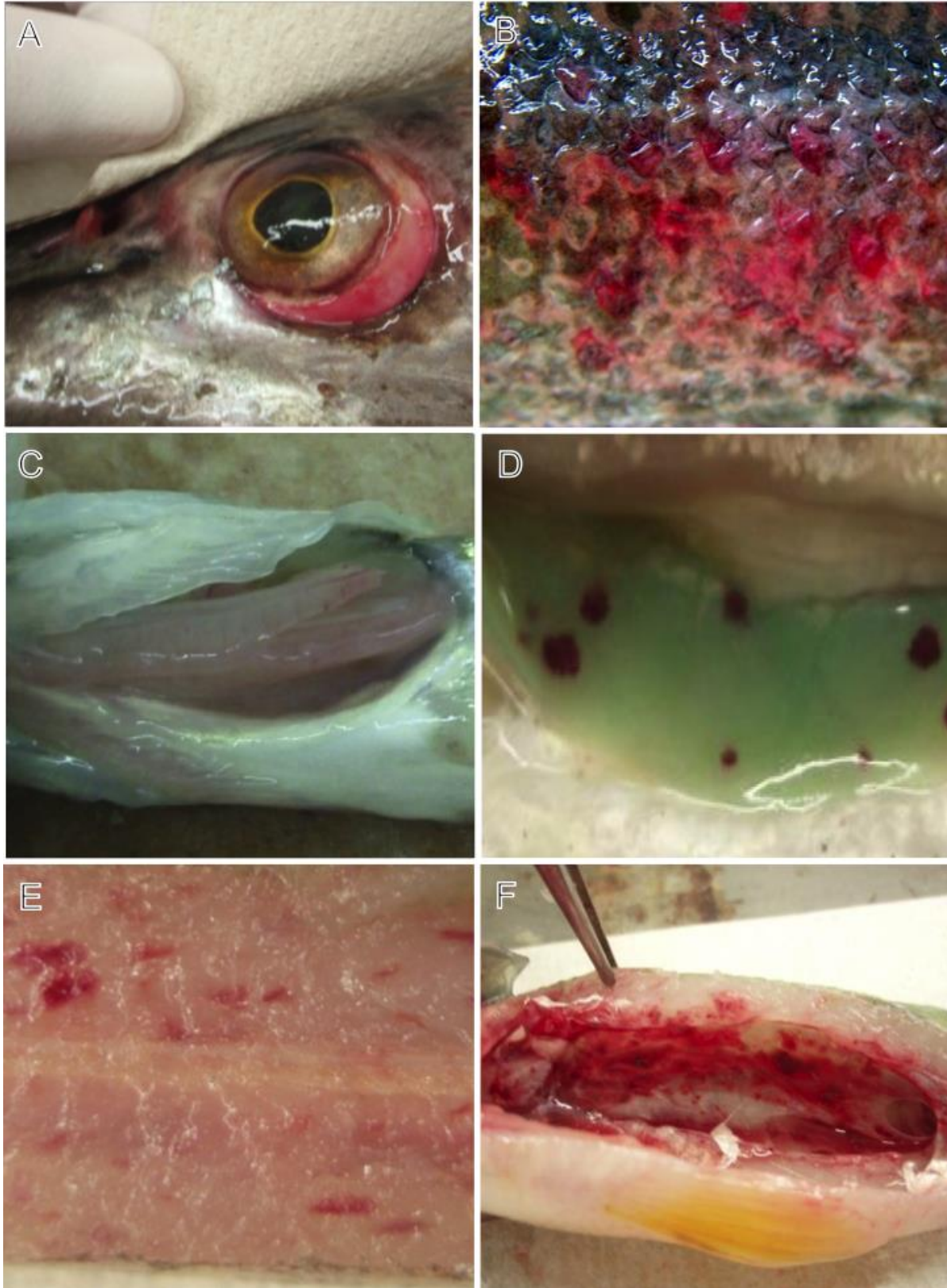

Figure 2. Gross lesions related to VHSV IVb in Muskellunge (A,B,C,D), Freshwater Drum (E), and Lake Herring (F), including periorbital erythema (A), skin hemorrhages (B), pale gills (C), liver (D), multifocal hemorrhages in the skeletal muscle (E), and the inner wall of the swimbladder (F).

3. Internal Gross Signs

Internally, visceral mesenteries can show diffuse hemorrhage, the kidneys and liver can be hyperemic, swollen, and discolored, liver can have multifocal hemorrhages and hemorrhages can occur in the skeletal muscle (Figure 2). In chronic or neurologic manifestation, fish may show no internal gross signs.

4. Histopathological Changes

Histopathological changes of VHS may be widespread in the internal organs (Al-Hussinee et al. 2011; Lovy et al. 2012). Changes occur frequently in the kidney, spleen, liver, gastro-intestinal tract, and skeletal musculature (Figures 3 – 6). In Pacific Herring infected with genotype IVa, viral tropism during early infection was heavily directed at dermal fibroblasts, fibroblasts near the cartilage at the base of the fins, and endothelial cells (Figure 3). Presumably, the endothelial tropism contributes to dissemination of the virus within the internal organs (Lovy et al. 2012). Hemorrhages in the skeletal muscle and other internal organs are the result of damage to the endothelium. The kidney and spleen are often severely affected, with the hematopoietic tissue being the principal site of viral replication. Extensive necrosis, pyknosis and karyolysis of the hematopoietic cells of these organs occur (Figures 4 & 5). Renal tubules may contain cells and cellular fragments. Multi-focal hepatocellular necrosis, and diffuse necrosis of submucosal cells of the gastro-intestinal tract can occur (Figure 6). During neurologic manifestation, degeneration of peripheral nerves and optic nerves may occur. In fish with neurologic disease, the virus may be cleared from the internal organs and persist in the brain and nerves. Often brain and nerves do not show histologic changes; however, the virus proteins can be visualized by immunohistochemical staining indicating active viral replication in these sites (Figure 6; refer to further description in Lovy et al. (2012)).

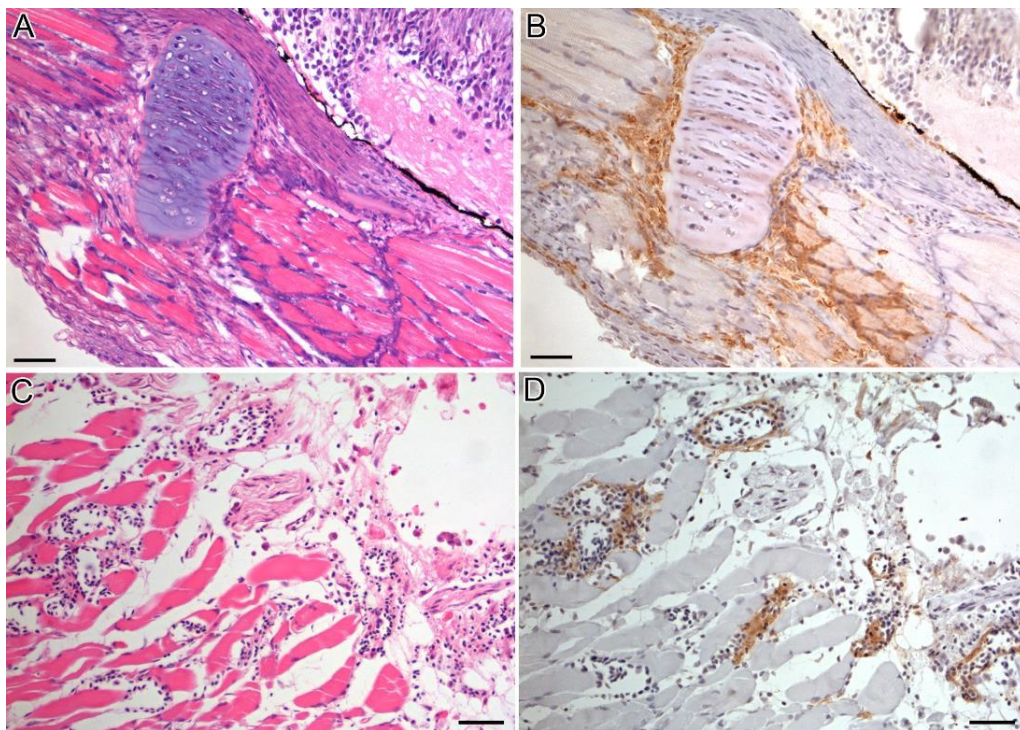

Figure 3. Pacific Herring with VHSV IVa. (A and B) The base of the fin with VHSV in fibroblasts surrounding the cartilage. (C and D) Blood vessels within the gut submucosa with endothelial necrosis which stains positive for VHSV. H&E staining in (A) and (C), and correlative sections with immunohistochemical staining for VHSV (golden-brown staining) in (B) and (D), respectively. Magnification bars = 20 μ m.

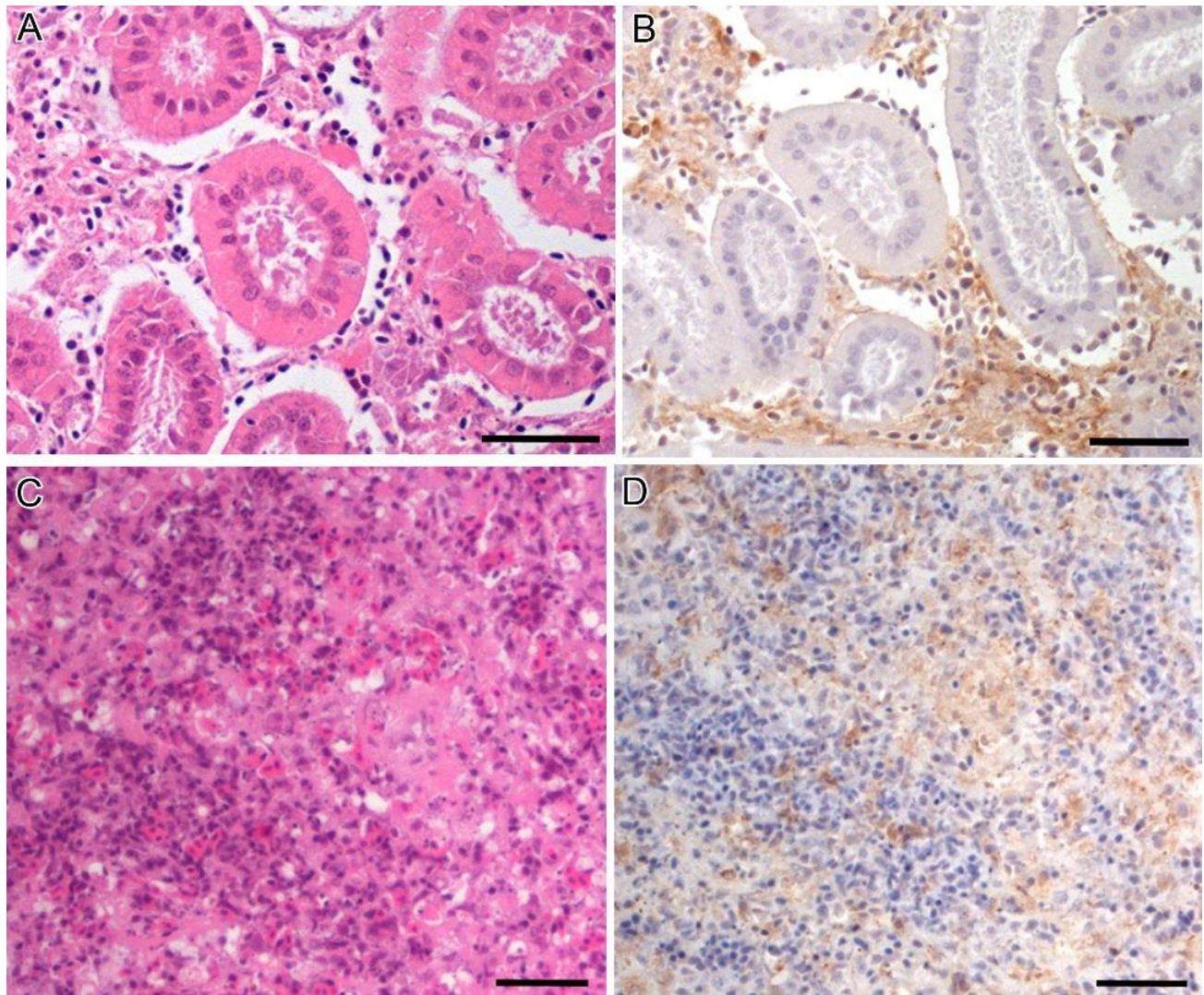

Figure 4. Pacific Herring with VHSV genotype IVa. Necrosis of the hematopoietic tissue and widespread staining for VHSV in the kidney (A and B) and the spleen (C and D). Staining with H&E in (A) and (C), and correlative sections with immunohistochemical staining for VHSV (golden-brown staining) in (B) and (D), respectively. Magnification bars = 20 µm.

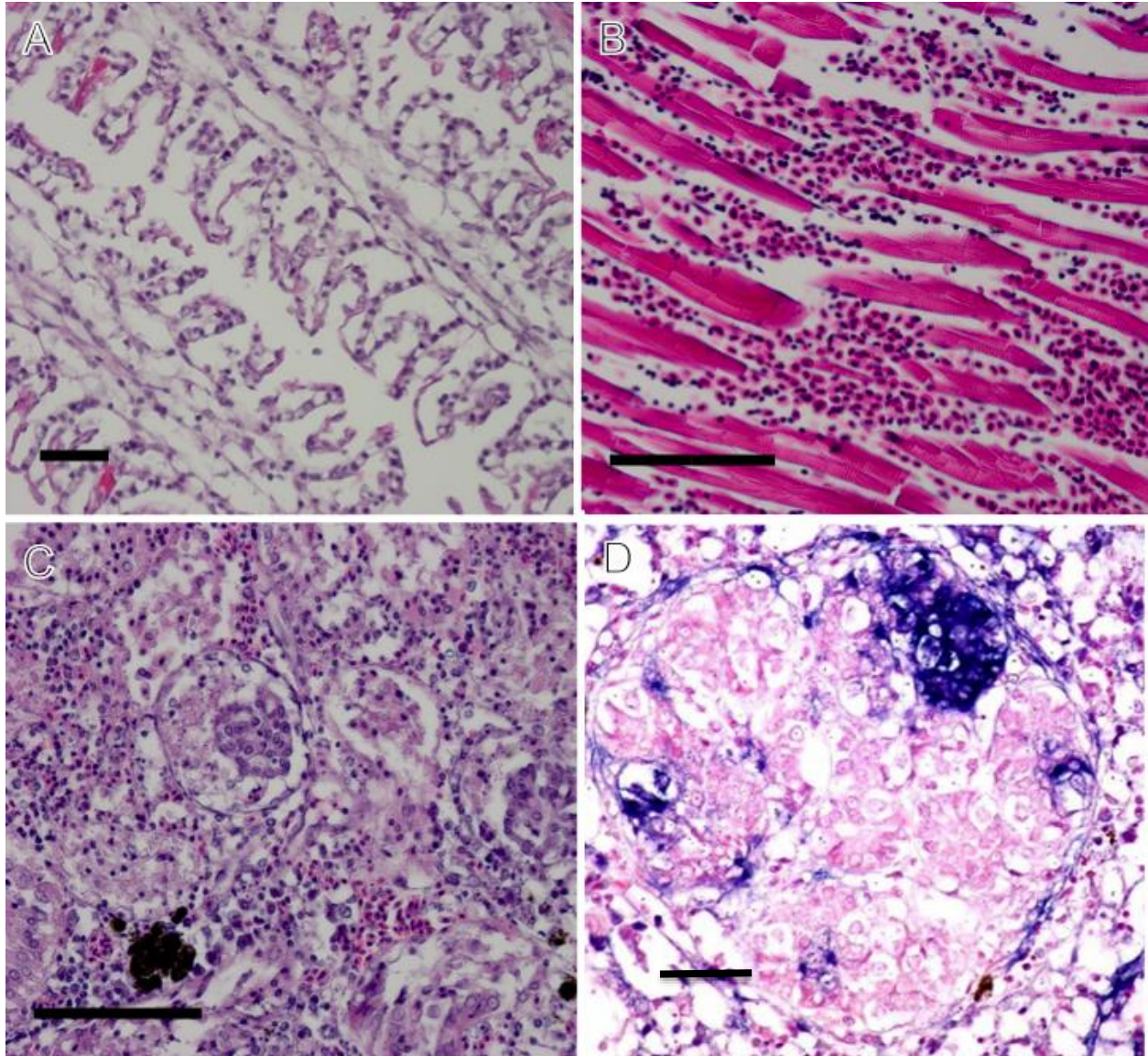

Figure 5. Histopathology of VHSV IVb in Muskellunge (A,B) and Yellow Perch (C,D) showing anemic gill lamellae (A), hemorrhages in the skeletal muscle (B), necrosis, pyknosis, and karyolysis of the hematopoietic cells of posterior kidney (C), and kidney glomerulus stained for VHSV (D). (A-C) H&E stain, (D) In-situ hybridization staining for VHSV. Notice the positive reaction in the endothelial lining. Magnification bar = 100 µm).

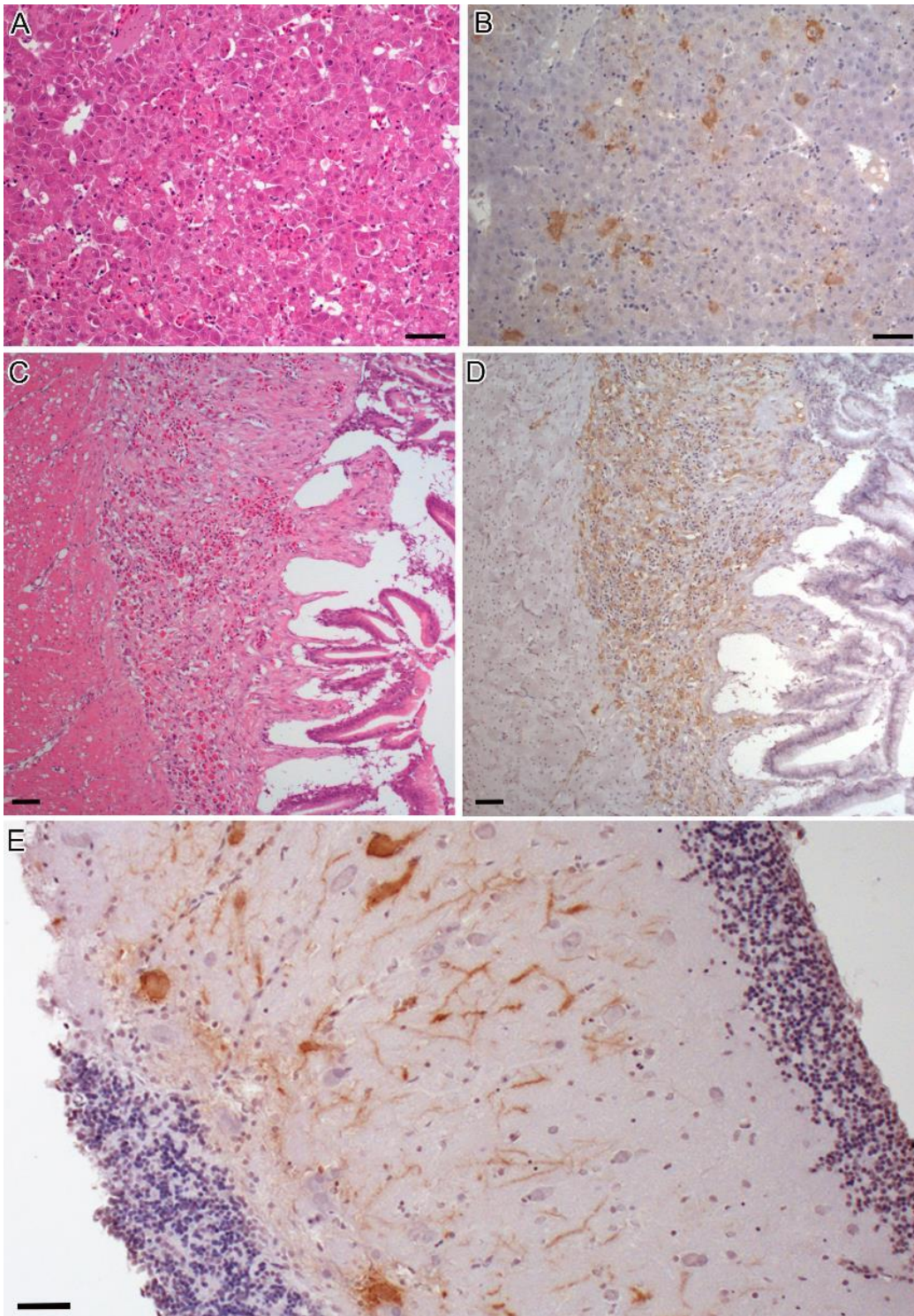

Figure 6. Pacific Herring with VHSV IVa. (A and B) Liver with multi-focal hepatocellular necrosis with hepatocytes in affected regions showing specific staining for VHSV. (C and D) Intestinal wall showing widespread necrosis of the submucosal tissue which correlates with VHSV-positive staining. (E) Brain from a herring with neurologic disease showing VHSV-specific staining in neurons. Staining with H&E in (A) and (C), and with immunohistochemical staining for VHSV (golden-brown staining) in (B), (D) and (E). Magnification bars = 20 μm.

E. Disease Diagnostic Procedures

1. Presumptive Diagnosis

Clinical signs and histopathological changes associated with VHS, as described in section D and figures 1-6, can aid in identifying VHSV as a possible causative agent. It must be noted that disease signs and histology are variable and cannot be used for definitive diagnosis or to distinguish VHS from the other fish viral diseases. Additionally, the absence of clinical signs does not indicate that the fish are free from VHSV. Consequently, virological examination using a cell culture assay and/or molecular detection via PCR is required for diagnosis of VHSV, as further described below. VHSV is a notifiable disease to the OIE, thus after presumptively identifying VHSV, the result should be reported immediately to the appropriate regulatory agency. Figure 7 summarizes testing flow for presumptive and confirmatory diagnostic assays.

For cell culture assays, *Epithelioma papulosum cyprini* (EPC), Fathead Minnow (FHM) and Bluegill Fry (BF-2) cell lines are recommended as they are sensitive for the detection of VHSV. The Bluegill Fry (BF-2) cell line will detect all genotypes and is most sensitive for detection of genotypes I-III (Lorenzen et al. 1999; Nishizawa et al. 2006), whereas the EPC cell line has been shown to be highly sensitive for genotype IV (USGS, 2007). Cytopathic effects (CPE) in the EPC cell line are demonstrated in Figure 8. During incubation, it is critically important that the pH of the medium remain within the range of 7.4 - 7.8 because it has been suggested that the glycoprotein of VHSV undergoes a pH-dependent conformational change that can prevent development of cytopathic effect (CPE) in acidic cultures (Gaudin et al. 1995). This is especially problematic for cell lines derived from coolwater species that continue to metabolize efficiently at the incubation temperatures of the assay. For diagnostic cases of clinical fish suspected for VHS, samples should be processed independently and not pooled with other fish samples. When screening asymptomatic fish, pooling tissue samples from up to 5 fish is common.

Various polymerase chain reaction (PCR) assays have been validated for presumptive detection/diagnosis of VHSV, of which three are widely used (Garver et al. 2011; Jonstrup et al. 2013; Kim et al. 2018). These assays may be utilized to obtain reliable results with a fast turn-around compared to using viral cell culture assays. Two of these are TaqMan-based real-time reverse transcription PCR (rRT-PCR) assays targeting the N-gene and are sensitive for detection of all genotypes; one includes a separate step to generate complementary DNA (cDNA) (Garver et al. 2011), which is advantageous for sample storage since DNA is more stable than RNA. The other is a one-step assay (Jonstrup et al. 2013) that has the reverse transcription step built into the PCR, reducing the number of pipetting steps in the assay. Comparison of various rRT-PCR assays across multiple laboratories in the USA has demonstrated that the Jonstrup et al. (2013) assay produced the most consistent analytical performance for diagnosis of all VHSV genotypes (Warg et al. 2014a) and had high sensitivity and specificity (Warg et al. 2014b). The Jonstrup et al. (2013) assay has at least comparable diagnostic sensitivity to cell culture methods (Jonstrup et al. 2013; Warg et al. 2014b). A third assay by Kim et al. (2018) is a conventional PCR (RT-PCR) also targeting the N-gene and, similar to the two assays above, has been well validated according to the OIE standards. Section 2 of the Inspection manual herein has adopted the use of the one-step rRT-PCR assay by Jonstrup et al. (2013). See further details in Section 2 of this manual. The three aforementioned PCR assays may be used to screen asymptomatic fish or fish showing clinical disease signs. Similar to viral cell culture assays, fish exhibiting clinical signs in diagnostic cases should not be pooled, whereas screening of asymptomatic fish may be pooled with up to 5 fish. When using 5-fish pools, tissue processing protocols similar to those employed in virus isolation assays should be used. If negative results are obtained using these molecular assays, then these samples are considered negative and no further testing is necessary. If a positive result is obtained, then further work utilizing a second independent

assay is required to confirm this finding (see below and Figure 7).

2. Confirmatory Diagnosis

Following the observance of CPE in cell culture consistent with VHSV, confirmatory testing must be performed. Molecular assays, including either conventional or rRT-PCR, have been extensively validated for use in confirmation of VHSV (Garver et al. 2011; Jonstrup et al. 2013; Warg et al. 2014a; Warg et al. 2014b; Kim et al. 2018). Additionally, determination of genotype can be done by sequencing of the PCR amplicon, thus conventional PCR is ideally utilized for identification of VHSV. A conventional PCR described by Hedrick et al. (2003) targets the G-gene, which is most informative for genotyping. Protocols for sequence analysis are further detailed (Hedrick et al. 2003; Snow et al. 2004; Garver et al. 2013). Other, less commonly used methods also exist for confirming the virus, including a serum-based virus neutralization assay (Millard and Faisal, 2012a,b), immunoblot assay (McAllister and Schill 1986; McAllister and Owens 1987), enzyme-linked immunosorbent assay (ELISA; Way and Dixon 1988; Olesen and Jorgensen 1991; Mourton et al. 1992; Faisal et al, 2019), fluorescent antibody test (FAT; Lorenzen et al. 1988), and DNA probe (Batts et al. 1993). For the virus neutralization assay, the cell cultures and the conditions of incubation and pH control must be maintained as indicated above. Antiserum specific to each serotype must be used in the virus neutralization assay because three serological types of VHSV can be distinguished by certain neutralizing antisera. For the ELISA and FAT, polyclonal or monoclonal antibodies are available that react with all VHSV serotypes.

If a presumptive VHSV PCR positive sample is negative using a different confirmatory PCR assay, then a single repeat of testing on the sample should be conducted. The repeat test should include re-extraction of RNA from the testing sample. Both RNA samples, the original RNA extracted and the RNA from the repeat extraction should be evaluated. If negative after the repeat run, the presumptive assay should be repeated to confirm that it is in fact positive. If the original presumptive test has been confirmed as positive, then this test result should be reported out as suspect, and further sampling of the population may be warranted. If both the presumptive and confirmatory tests are negative when repeated, then the sample should be reported as negative. If a presumptive positive detection of VHSV occurred by using PCR on tissues from wild fish from known VHSV-positive zones, then confirmation may be done using a conventional RT-PCR assay, that detects all genotypes of VHSV and is independent from the initial PCR, such as those described by Hedrick et al. (2003) and Kim et al. (2018), and sequence analysis to confirm the genotype (Hedrick et al. 2003; Snow et al. 2004; Garver et al. 2013). If a presumptive positive detection of VHSV occurred by using rRT-PCR or the conventional PCR (Kim et al. 2018) in farmed fish or wild fish collected from a non-VHSV endemic zone, then this suspected positive result must be confirmed by virus isolation in cell culture. Confirmed isolates of VHSV from a new host species or a new geographic area should be sent to a reference laboratory (e.g., the NVSL) for additional confirmation and the finding reported to state or national fisheries agencies. For confirmation in a reference laboratory, it is recommended to send a duplicate tissue sample, which has not been previously extracted or processed.

Phylogenetic analysis of viral gene nucleotide sequences utilized to genotype VHSV provides data for epidemiological studies that may lead to better understanding on the origin and/or an extension of the range of a particular genotype and ultimately better pathogen control. Sequence analysis and genotyping may be conducted at a research or diagnostic laboratory or sent to a reference lab. It is worthy of noting that the reference laboratory will sequence the virus as part of the confirmation process, thus sequencing may not be necessary by individual testing labs. For the confirmatory diagnosis, it is recommended to amplify and sequence the G-gene, since to date this is the most informative gene for genotyping and abundant data exists for this gene from other viral sequences for comparison. Primers for amplification of the G-gene and cycling conditions for conventional PCR for the North American genotype (IV) have been established (Hedrick et al. 2003; Garver et al.

2013). A nested PCR can be utilized to obtain the central region of the G-gene (Hedrick et al. 2003) and other primer combinations can yield the entire G-gene (Garver et al. 2013) for the most complete sequence and resolution of the genotype. Direct sequencing may be done from the PCR amplicon.

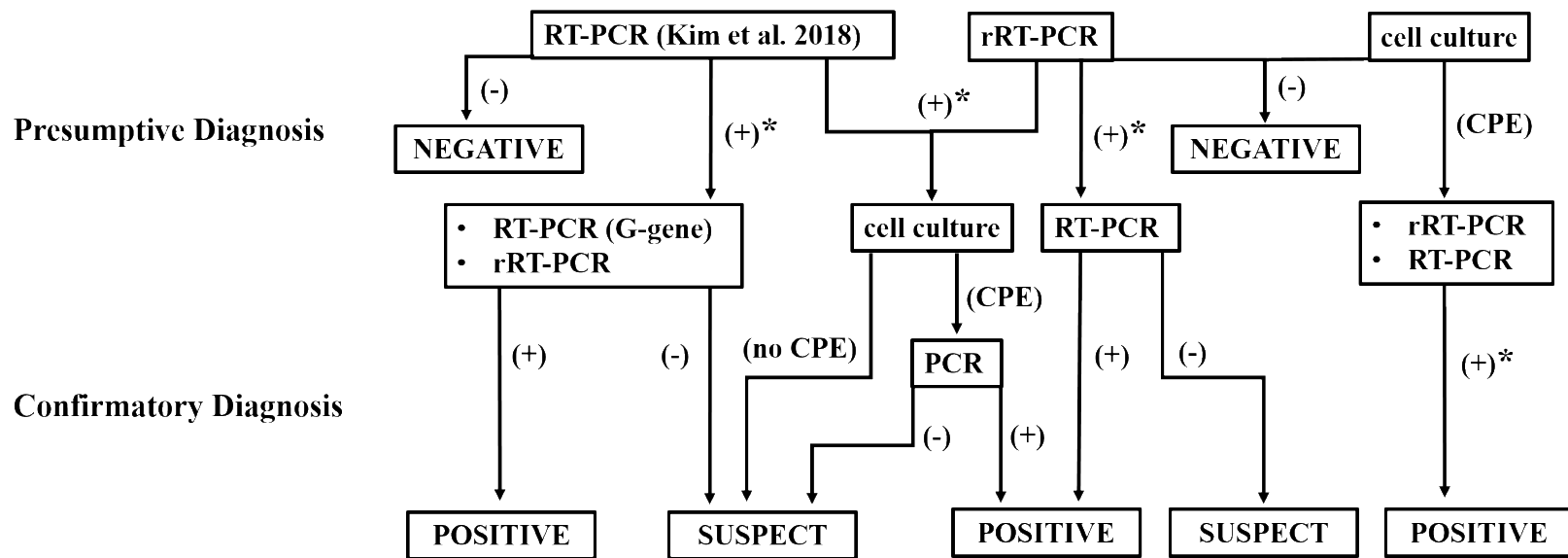

Figure 7. Typical testing scheme for diagnosing VHSV. When VHSV is suspected (*), then this should be reported immediately to a regulatory authority. Confirming VHSV requires two independent positive assays. POSITIVE samples should be sequenced and genotyped. If confirmatory tests are negative, samples are SUSPECT and reported as such unless additional action is taken, such as retesting, resampling or use of an alternative assay.

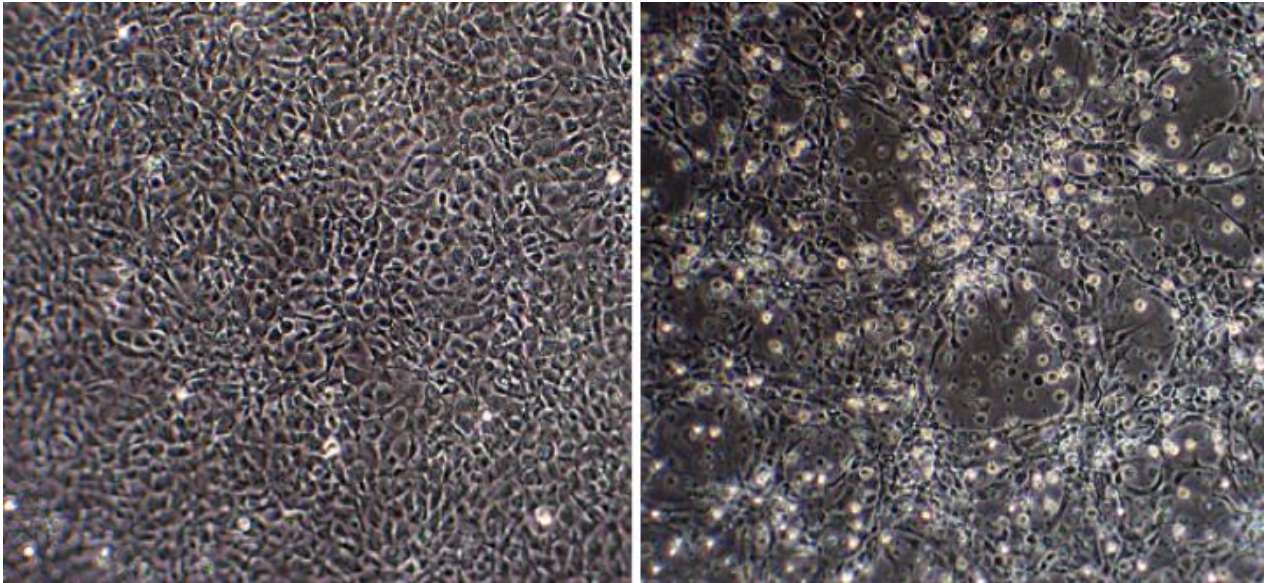

Figure 8. VHSV induced cytopathic effect (CPE) on the EPC cell line. (A) Negative control cells. (B) 48 hours post-inoculation. Notice cell rounding and lysis of cell sheet.

F. Procedures for Detecting Subclinical Infections

Subclinical infections can be detected by cell culture assay, rRT-PCR (Garver et al. 2011; Jonstrup et al. 2013) or conventional RT-PCR (Kim et al. 2018). In some instances, VHSV has only been detected by examination of certain tissues or organs such as the brain. Because the virus has been shown to persist in brain and nerves for extended periods, brain should be included in the sample, especially when no clinical disease signs are apparent. Follow the procedures outlined above for presumptive and confirmatory diagnosis. Detection of VHSV by rRT-PCR (Garver et al. 2011; Jonstrup et al. 2013) on RNA extracted directly from tissue homogenates prepared following typical virus isolation tissue processing protocols on five-fish pools is as sensitive as isolation of VHSV in cell culture (Garver et al. 2011; Jonstrup et al. 2013). However, the impact of pooling fish samples on any of the VHSV assay's diagnostic sensitivity has not been well studied, yet it is typical to process samples in five-fish pools for virus isolation. When low viral concentrations would be expected in samples, i.e. when screening fish populations not exhibiting clinical signs and/or looking at large fish, it would be beneficial to test individual fish instead of pooling samples. It is possible that pooling fish will dilute individual samples to undetectable levels. Brain and kidney pools from individual fish would be an ideal sample when screening for subclinical infections.

G. Procedures for Determining Prior Exposure to the Etiological Agent

The specific immune response among survivors of VHS epizootics and unapparent virus carriers varies with both the fish and season of the year. Nevertheless, detection of VHSV-specific antibody can be useful as part of a VHSV surveillance program for evidence of past infections (Millard and Faisal 2012a,b; Millard et al. 2014, Faisal et al. 2019) and for determining the status of the protective immune response following vaccination (Bernard et al. 1983; Olesen and Jorgensen 1986, Standish et al. 2016; Standish and Faisal 2017).

H. Procedures for Transportation and Storage of Samples to Ensure Maximum Viability and Survival of the Etiological Agent

Tissue storage varies according to the testing protocols to be utilized. Optimal tissue samples should be maintained on ice, preferably below 4°C, but not frozen. Tissue samples should be submerged in transport medium, preferably cell culture medium (pH 7.4 - 7.8) with added antibiotics. The OIE (2019) recommends the combination of 200 International Units (IU) penicillin, 200 µg streptomycin, and 200 µg kanamycin per ml of transport medium. Samples should be processed within 48 h.

Freezing of samples may be appropriate in certain testing regimes. Whole fish or tissue samples may be frozen immediately following collection and maintained frozen at -80°C until further processing. If only PCR assays are to be utilized and immediate freezing or maintaining frozen samples is not possible, then the tissue may be preserved in an RNA preservative. Tissue in RNA preservative is not suitable for cell culture assays. Frozen tissues are suitable for evaluation by RT-PCR or rRT-PCR. Freezing is known to reduce infectivity of the virus (Arkush et al. 2006; Phelps et al. 2013), though the virus can still be isolated in cell culture after freezing, particularly from clinical fish with heavy concentrations of virus. Thus, frozen samples from clinical fish that are expected to have higher concentrations of virus should still yield a high likelihood for isolation of the virus in cell culture. Considering the potential for reduced viral infectivity following freezing, it is suspected that sensitivity of cell culture will be reduced in frozen samples. Samples should not be stored in glycerol because VHS virus has been shown to be inactivated using this method.

I. Procedures for Enumeration of VHSV

The EPC cell line is recommended for enumeration of VHSV infectious units via a plaque assay or TCID₅₀ assay. Virus adsorption to EPC cells can be enhanced by pretreating the cells with a 7% solution (final concentration) of polyethylene glycol (PEG: 20,000 MW (Sigma Aldrich Catalog # P-2263); Batts and Winton 1989) or by adding DEAE dextran (Campbell and Wolf 1969; 50 µg/mL final concentration). Quantitative rRT-PCR assays have been developed that can be used to estimate virus genome loads for some (Chico et al. 2006; Hope et al. 2010) or all strains of VHSV (Garver et al. 2011; Jonstrup et al. 2013).

J. Procedures for Determination of Disease-free Status

Inspection procedures for determination of disease-free status rely upon negative findings on viral assays using cell culture or PCR. Viral assays using cell culture are ideal for conducting fish health inspections, as cell lines detect active replication of numerous viruses of concern as well as previously unknown agents. Molecular detection by rRT-PCR (Garver et al. 2011; Jonstrup et al. 2013) or by RT-PCR (Kim et al. 2018) has been recognized as equivalent in sensitivity as viral cell culture assays. All genotypes of the virus can be detected using these methods, and all have been well validated according to the OIE (2019). Negative results with use of any of these assays are considered negative, and any positive results must be confirmed as outlined above.

References

- Al-Hussiney, L., S. Lord, R. M. W. Stevenson, R. N. Casey, G. H. Groocock, K. L. Britt, K. H. Kohler, G. A. Wooster, R. G. Getchell, P. R. Bowser, and J. S. Lumsden. 2011. Immunohistochemistry and pathology of multiple Great Lakes fish from mortality events associated with viral hemorrhagic septicemia virus type IVb. *Diseases of Aquatic Organisms* 93(2):117-27. <https://doi.org/10.3354/dao02285>.
- Arkush, K. D., H. L. Mendonca, A. M. McBride, S. Yun, T. S. McDowell, and R. P. Hedrick. 2006. Effects of temperature on infectivity and of commercial freezing on survival of the North American strain of viral hemorrhagic septicemia virus (VHSV). *Diseases of Aquatic Organisms* 69(2-3):145-51. <https://doi.org/10.3354/dao069145>.
- Bain, M. B., E. R. Cornwell, K. M. Hope, G. E. Eckerlin, R. N. Casey, G. H. Groocock, R. G. Getchell, P. R. Bowser, J. R. Winton, W. N. Batts, A. Cangelosi, and J. W. Casey. 2010. Distribution of an invasive aquatic pathogen (viral hemorrhagic septicemia virus) in the Great Lakes and its relationship to shipping. *PLoS ONE [online serial]* 5:e10156. <https://doi.org/10.1371/journal.pone.0010156>.
- Batts, W. N., and J. R. Winton. 1989. Enhanced detection of infectious hematopoietic necrosis virus and other fish viruses by pretreatment of cell monolayers with polyethylene glycol. *Journal of Aquatic Animal Health* 1:284-290. [https://doi.org/10.1577/1548-8667\(1989\)001<0284:EDOIHN>2.3.CO;2](https://doi.org/10.1577/1548-8667(1989)001<0284:EDOIHN>2.3.CO;2).
- Batts, W. N., C. K. Arakawa, J. Bernard, and J. R. Winton. 1993. Isolates of viral hemorrhagic septicemia virus from North America and Europe can be detected and distinguished by DNA probes. *Diseases of Aquatic Organisms* 17:67-71. <https://doi.org/10.3354/dao017067>.
- Batts, W. N., G. Traxler, and J. R. Winton. 1991. Factors affecting the efficiency of plating for selected fish rhabdoviruses. pp. 17-24. *In: Proceedings of the Second International Symposium on Viruses of Lower Vertebrates, July 29-31, 1991, Corvallis, Oregon.*
- Benmansour, A., B. Basurco, A. F. Monnier, P. Vende, J. R. Winton, and P. de Kinkelin. 1997. Sequence variation of the glycoprotein gene identifies three distinct lineages within field isolates of viral haemorrhagic septicaemia virus, a fish rhabdovirus. *Journal of General Virology* 78:2837-2846. <https://doi.org/10.1099/0022-1317-78-11-2837>.
- Bernard, J., P. de Kinkelin, and M. Bearzotti-Le Berre. 1983. Viral hemorrhagic septicemia of rainbow trout: relation between the G polypeptide and antibody production in protection of the fish after infection with the F25 attenuated variant. *Infection and Immunity* 39:7-14.
- Boonthai, T., T. P. Loch, Q. Zhang, M. G. Van Deuren, M. Faisal, G. E. Whelan, and S. J. Herbst. 2018. Retail baitfish in Michigan harbor serious fish viral pathogens. *Journal of Aquatic Animal Health* 30:253-263. <https://doi.org/10.1002/aah.10034>.
- Bowden, T.J. 2003. A study of the susceptibility of Atlantic halibut, *Hippoglossus hippoglossus* (L.), to viral haemorrhagic septicaemia virus isolated from turbot, *Scophthalmus maximus* (L.). *Journal of Fish Diseases* 26:207-212. <https://doi.org/10.1046/j.1365-2761.2003.00445.x>.
- Brudeseth, B. E., R. S. Raynard, J. A. King, and O. Evensen. 2005. Sequential pathology after experimental

- infection with marine viral hemorrhagic septicemia virus isolates of low and high virulence in turbot (*Scophthalmus maximus* L). *Veterinary Pathology* 42(1):9-18. <https://doi.org/10.1354/vp.42-1-9>.
- Campbell, J. B., and K. Wolf. 1969. Plaque assay and some characteristics of Egtved virus (virus of viral hemorrhagic septicemia of rainbow trout). *Canadian Journal of Microbiology* 15:635-637. <https://doi.org/10.1139/m69-108>.
- Cornwell, E. R., C. A. Bellmund, G. H. Groocock, P. Ting Wong, K. L. Hambury, R. G. Getchell, and P. R. Bowser. 2013. Fin and gill biopsies are effective nonlethal samples for detection of *Viral hemorrhagic septicemia virus* genotype IVb. *Journal of Veterinary Diagnostic Investigation* 25:203-209. <https://doi.org/10.1177/1040638713476865>.
- Castric, J., J. Jeffroy, M. Bearzotti, and P. de Kinkelin. 1992. Isolation of viral haemorrhagic septicaemia virus (VHSV) from wild elvers *Anguilla anguilla*. *Bulletin of the European Association of Fish Pathologists* 12:21-23.
- CFIA, Canadian Food Inspection Agency. 2016. Notice to industry-viral haemorrhagic septicaemia virus detected in Atlantic herring in Newfoundland and Labrador. <https://www.inspection.gc.ca/animal-health/aquatic-animals/diseases/reportable-diseases/vhs/notice-to-industry/eng/1472157238776/1472157349638>
- Chico, V., N. Gomez, A. Estepa, and L. Perez. 2006. Rapid detection and quantitation of viral hemorrhagic septicemia virus in experimentally challenged rainbow trout by real-time rt-PCR. *Journal of Virological Methods* 132:154-159. <https://doi.org/10.1016/j.jviromet.2005.10.005>.
- Cieslak, M., S. S. Mikkelsen, H. F. Skall, M. Baud, N. Diserens, M. Y. Engelsma, O. L. Haenen, S. Mousakhani, V. Panzarin, T. Wahli, N. J. Olesen, and H. Schütze. 2016. Phylogeny of the viral hemorrhagic septicemia virus in European aquaculture. *PLoS One* 11:e0164475. <https://doi.org/10.1371/journal.pone.0164475>.
- Cuong, T. V. and N. T. Thoa. 2020. Effect of high glucose-induced hyperglycemia on viral haemorrhagic septicaemia virus (VHSV) infection in adult zebrafish. *Vietnam Journal of Science and Technology* 58(1):1-11. <https://doi.org/10.15625/2525-2518/58/1/13530>.
- Dale, O. B., I. Ørpetveit, T. M. Lyngstad, S. Kahns, H. F. Skall, N. J. Olesen, and B. H. Dannevig. 2009. Outbreak of viral haemorrhagic septicaemia (VHS) in seawater-farmed rainbow trout in Norway caused by VHS virus genotype III. *Diseases of Aquatic Organisms* 85(2):93-103. <https://doi.org/10.3354/dao02065>.
- de Kinkelin, P., and M. Le Berre. 1977. Isolement d'un Rhabdovirus pathogène de la Truite Fario (*Salmo trutta* L., 1766). *Comptes Rendus de l'Academie des Sciences à Paris* 284:101-104.
- de Kinkelin, P., P. Daniel, A. M. Hattenberger-Baudouy, and A. Benmansour. 1999. The largemouth bass (*Micropterus salmoides*): a novel host for viral haemorrhagic septicaemia virus (VHSV). 9th International Conference on Diseases of Fish and Shellfish of the EAAP Abstract book, pp 174.
- Dixon, P. F. 1999. VHSV came from the marine environment: Clues from the literature, or just red herrings? *Bulletin of the European Association of Fish Pathologists* 19:60-65.
- Dixon, P. F., S. Feist, E. Kehoe, L. Parry, D. M. Stone, and K. Way. 1997. Isolation of viral haemorrhagic septicaemia virus from Atlantic herring *Clupea harengus* from the English Channel. *Diseases of*

- Aquatic Organisms 30:81-89. <https://doi.org/10.3354/dao030081>.
- Dopazo, C. P., I. Bandin, C. Lopez-Vasquez, J. Lamas, M. Noya, and J. L. Barja. 2002. Isolation of viral hemorrhagic septicemia virus from Greenland halibut *Reinhardtius hippoglossoides* caught at the Flemish Cap. Diseases of Aquatic Organisms 50:171-179. <https://doi.org/10.3354/dao050171>.
- Dorson, M., B. Chevassus, and C. Torhy. 1991. Comparative susceptibility of three species of char and of rainbow trout X char triploid hybrids to several pathogenic salmonid viruses. Diseases of Aquatic Organisms 11:217-224. <https://doi.org/10.3354/dao011217>.
- Einer-Jensen, K., P. Ahrens, R. Forsberg, and N. Lorenzen. 2004. Evolution of the fish rhabdovirus viral haemorrhagic septicaemia virus. Journal of General Virology 85:1167-1179. <https://doi.org/10.1099/vir.0.79820-0>.
- Einer-Jensen, K., P. Ahrens, and N. Lorenzen. 2005a. Parallel phylogenetic analyses using the N, G or Nv gene from a fixed group of VHSV isolates reveal the same overall genetic typing. Diseases of Aquatic Organisms 67:39-45. <https://doi.org/10.3354/dao067039>.
- Einer-Jensen, K., J. Winton, and N. Lorenzen. 2005b. Genotyping of the fish rhabdovirus, viral haemorrhagic septicaemia virus, by restriction fragment length polymorphisms. Veterinary Microbiology 106:167-178. <https://doi.org/10.1016/j.vetmic.2004.12.008>.
- Elsayed, E., M. Faisal, M. Thomas, G. Whelan, W. Batts, and J. Winton. 2006. Isolation of viral haemorrhagic septicaemia virus from muskellunge, *Esox masquinongy* (Mitchill), in Lake St Clair, Michigan, USA reveals a new sublineage of the North American genotype. Journal of Fish Diseases 29:611-619. <https://doi.org/10.1111/j.1365-2761.2006.00755.x>.
- Escobar, L. E., J. Escobar-Dodero, and N. B. D. Phelps. 2018. Infectious disease in fish: global risk of viral hemorrhagic septicemia virus. Reviews in Fish Biology and Fisheries 28:637-655. <https://doi-org.proxy.library.cornell.edu/10.1007/s11160-018-9524-3>.
- Faisal, M., and C. A. Schulz. 2009. Detection of viral hemorrhagic septicemia virus (VHSV) from the leech *Myzobdella lugubris* Leidy, 1851. Parasites and Vectors 2:45. <https://doi.org/10.1186/1756-3305-2-45>.
- Faisal, M., and A. D. Winters. 2011. Detection of viral hemorrhagic septicemia virus (VHSV) from *Diporeia* spp. (Pontoporeiidae, Amphipoda) in the Laurentian Great Lakes, USA. Parasites and Vectors 4:2. <https://doi.org/10.1186/1756-3305-4-2>.
- Faisal, M., I. F. Standish, M. A. Vogelbein, E. V. Millard, and S. L. Kaattari. 2019. Production of a monoclonal antibody against of muskellunge (*Esox masquinongy*) IgM heavy chain and its use in development of an indirect ELISA for titrating circulating antibodies against VHSV-IVB. Fish and Shellfish Immunology 88:464-471. <https://doi.org/10.1016/j.fsi.2019.03.002>.
- Gadd, T., M. Jakava-Viljanen, K. Einer-Jensen, E. Ariel, P. Koski, and L. Sihvonen. 2010. Viral haemorrhagic septicaemia virus (VHSV) genotype II isolated from European river lamprey *Lampetra fluviatilis* in Finland during surveillance from 1999 to 2008. Diseases of Aquatic Organisms 88:189-198. <https://doi.org/10.3354/dao02169>.
- Gagné, N., A.-M. MacKinnon, L. Boston, B. Souter, M. Cook-Versloot, S. Griffiths, and G. Olivier. 2007. Isolation of viral haemorrhagic septicaemia virus from mummichog, stickleback, striped

- bass and brown trout in eastern Canada. *Journal of Fish Diseases* 30:213-223. <https://doi.org/10.1111/j.1365-2761.2007.00802.x>.
- Garver, K. A., L. M. Hawley, C. A. McLure, T. Schroeder, S. Aldous, F. Doig, M. Snow, S. Edes, C. Baynes, and J. Richard. 2011. Development and validation of a reverse transcription quantitative PCR for universal detection of viral hemorrhagic septicemia virus. *Diseases of Aquatic Organisms* 95:97-112. <https://doi.org/10.3354/dao02344>.
- Garver, K. A., G. S. Traxler, L. M. Hawley, J. Richard, J. P. Ross, and J. Lovy. Molecular epidemiology of viral hemorrhagic septicemia virus (VHSV) in British Columbia, Canada, reveals transmission from wild to farmed fish. *Diseases of Aquatic Organisms* 104(2):93-104. <https://doi.org/10.3354/dao02588>.
- Gaudin, Y., P. deKinkelin, and A. Benmansour. 1999. Mutations in the glycoprotein of viral haemorrhagic septicaemia virus that affect virulence for fish and the pH threshold for membrane fusion. *Journal of General Virology* 80:1221-1229. <https://doi.org/10.1099/0022-1317-80-5-1221>.
- Getchell R. G., E. R. Cornwell, G. H. Groocock, P. T. Wong, L. L. Coffee, G. A. Wooster, and P. R. Bowser. 2013. Experimental transmission of VHSV genotype IVb by predation. *Journal of Aquatic Animal Health* 25:221-229. <https://doi.org/10.1080/08997659.2013.811126>.
- Ghittino, P. 1965. Viral hemorrhagic septicemia (VHS) in rainbow trout in Italy. *Annals of the New York Academy of Sciences* 126(1):468-78. <https://doi.org/10.1111/j.1749-6632.1965.tb14295.x>.
- Goodwin, A. E., and G. E. Merry. 2011a. Replication and persistence of VHSV IVb in freshwater turtles. *Diseases of Aquatic Organisms* 94(3):173-77. <https://doi.org/10.3354/dao02328>.
- Goodwin, A. E., and G. E. Merry. 2011b. Mortality and carrier status of bluegills exposed to viral hemorrhagic septicemia virus genotype IVb at different temperatures. *Journal of Aquatic Animal Health* 23:85-91. <https://doi.org/10.1080/08997659.2011.574086>.
- Groocock, G. H., R. G. Getchell, G. A. Wooster, K. L. Britt, W. N. Batts, J. R. Winton, R. N. Casey, J. W. Casey, and P. R. Bowser. 2007. Detection of viral hemorrhagic septicemia in round gobies in New York State (USA) waters of Lake Ontario and the St. Lawrence River. *Diseases of Aquatic Organisms* 76:187-192. <https://doi.org/10.3354/dao076187>.
- Guðmundsdóttir, S., N. Vendramin, A. Cuenca, H. Sigurðardóttir, A. Kristmundsson, T. M. Iburg, and N. J. Olesen. 2019. Outbreak of viral haemorrhagic septicaemia (VHS) in lumpfish (*Cyclopterus lumpus*) in Iceland caused by VHS virus genotype IV. *Journal of Fish Diseases* 42(1):47-62. <https://doi.org/10.1111/jfd.12910>.
- Harmache, A., M. LeBerre, S. Droineau, M. Giovannini, and M. Brémont. 2006. Bioluminescence imaging of live infected salmonids reveals that the fin bases are the major portal of entry for *Novirhabdovirus*. *Journal of Virology* 80:3655-3659. <https://doi.org/10.1128/JVI.80.7.3655-3659.2006>.
- Hawley, L. M., and K. A. Garver. 2008. Stability of viral hemorrhagic septicemia virus (VHSV) in freshwater and seawater at various temperatures. *Diseases of Aquatic Organisms* 82(3):171-178. <https://doi.org/10.3354/dao01998>.
- He, M., X. H. Yan, Y. Liang, X. Sun, and C. Teng. 2014. Evolution of the viral hemorrhagic septicemia

- virus: divergence, selection and origin. *Molecular Phylogenetics and Evolution* 77:34-40. <https://doi.org/10.1016/j.ympev.2014.04.002>.
- Hedrick, R. P., W. N. Batts, S. Yun, G. S. Traxler, J. Kaufman, and J. R. Winton. 2003. Host and geographic range extensions of North American strain of viral hemorrhagic septicemia virus. *Diseases of Aquatic Organisms* 55:211-220. <https://doi.org/10.3354/dao055211>.
- Hershberger, P. K., R. M. Kocan, N. E. Elder, T. R. Meyers, and J. R. Winton. 1999. Epizootiology of viral hemorrhagic septicemia virus in Pacific herring from the spawn-on-kelp fishery in Prince William Sound, Alaska, USA. *Diseases of Aquatic Organisms* 37:23-31. <https://doi.org/10.3354/dao037023>.
- Hershberger, P. K., J. L. Gregg, C. A. Grady, L. Taylor, and J. R. Winton. 2010. Chronic and persistent viral hemorrhagic septicemia virus infections in Pacific herring. *Diseases of Aquatic Organisms* 93(1):43-49. <https://doi.org/10.3354/dao02283>.
- Hershberger, P. K., K. A. Garver, and J. R. Winton. 2016. Principles underlying the epizootiology of viral hemorrhagic septicemia in Pacific herring and other fishes throughout the North Pacific Ocean. *Canadian Journal of Fisheries and Aquatic Sciences* 73(5):853-859. <https://doi.org/10.1139/cjfas-2015-0417>.
- Hope, K. M., R. N. Casey, G. H. Groocock, R. G. Getchell, P. R. Bowser, and J. W. Casey. 2010. Comparison of quantitative RT-PCR with cell culture to detect viral hemorrhagic septicemia virus (VHSV) IVb infections in the Great Lakes. *Journal of Aquatic Animal Health* 22:50-61. <https://doi.org/10.1577/H09-028.1>.
- Isshiki, T., T. Nagano, and T. Miyazaki. 2003. Susceptibility of various marine fish species to viral hemorrhagic septicemia virus isolated from Japanese flounder. *Fish Pathology* 38:113-115. <https://doi.org/10.3147/jsfp.38.113>.
- Ito, T., J. Kurita, K. Mori, and N. J. Olesen. 2016. Virulence of viral haemorrhagic septicaemia virus (VHSV) genotype III in rainbow trout. *Veterinary Research* 47(4):1-13. <https://doi.org/10.1186/s13567-015-0303-z>.
- Ito, T., and N. J. Olesen. 2013. Susceptibility of various Japanese freshwater fish species to an isolate of viral haemorrhagic septicaemia virus (VHSV) genotype IVb. *Diseases of Aquatic Organisms* 107:1-8. <https://doi.org/10.3354/dao02667>.
- Ito, T., and N. J. Olesen. 2017. Viral haemorrhagic septicaemia virus (VHSV) remains viable for several days but at low levels in the water flea *Moina macrocopa*. *Diseases of Aquatic Organisms* 127(1):11-18. <https://doi.org/10.3354/dao03185>.
- Jensen, N. J., B. Bloch, and J. L. Larsen. 1979. The ulcer-syndrome in cod (*Gadus morhua*). III. A preliminary virological report. *Nordisk Veterinærmedicin* 31:436-442.
- Jimenez de la Fuente, J., M. A. Marcotegui, M. L. San Juan, and B. Basurco. 1988. Diagnosis of viral diseases in salmonid farms in Spain. *Bulletin of the European Association of Fish Pathologists* 8:1-2.
- Jonstrup, S. P., S. Kahns, H. F. Skall, T. S. Boutrup, and N. J. Olesen. 2013. Development and validation of a novel taqman-based real-time RT-PCR assay suitable for demonstrating freedom from viral

- haemorrhagic septicaemia virus. *Journal of Fish Diseases* 36(1):9-23.
<https://doi.org/10.1111/j.1365-2761.2012.01416.x>.
- Kahns, S., H. F. Skall, R. S. Kaas, H. Korsholm, B. Bang Jensen, S. P. Jonstrup, M. J. Dodge, K. Einer-Jensen, D. Stone, and N. J. Olesen. 2012. European freshwater VHSV genotype Ia isolates divide into two distinct subpopulations. *Diseases of Aquatic Organisms* 99:23-35.
<https://doi.org/10.3354/dao02444>.
- Kent, M. L., G. S. Traxler, D. Kieser, J. Richard, S. C. Dawe, R. W. Shaw, G. Prosperi-Porta, J. Ketcheson, and T. P. T. Evelyn. 1998. Survey of salmonid pathogens in ocean-caught fishes in British Columbia, Canada. *Journal of Aquatic Animal Health* 10:211-219. [https://doi.org/10.1577/1548-8667\(1998\)010<0211:SOSPIO>2.0.CO;2](https://doi.org/10.1577/1548-8667(1998)010<0211:SOSPIO>2.0.CO;2).
- Kim, H. J., A. Cuenca, and N. J. Olesen. 2018. Validation of a novel one-step reverse transcription polymerase chain reaction method for detecting viral haemorrhagic septicaemia virus. *Aquaculture* 492:170-83. <https://doi.org/10.1016/j.aquaculture.2018.03.047>.
- Kim, R., and M. Faisal. 2010. Experimental studies confirm the wide host range of the Great Lakes viral haemorrhagic septicaemia virus genotype IVb. *Journal of Fish Diseases* 33:83-88.
<https://doi.org/10.1111/j.1365-2761.2009.01093.x>.
- Kim, R., and M. Faisal. 2011. Emergence and resurgence of the viral hemorrhagic septicemia virus (*Novirhabdovirus*, *Rhabdoviridae*, *Mononegavirales*). *Journal of Advanced Research* 2:9-23.
<https://doi.org/10.1016/j.jare.2010.05.007>.
- Kim, S. M., J. I. Lee, M. J. Hong, H. S. Park, and S. I. Park. 2003. Genetic relationship to the VHSV (viral hemorrhagic septicemia virus) isolates from cultured olive flounder, *Paralichthys olivaceus*, in Korea. *Journal of Fish Pathology* 16:1-12.
- Kim, W.S., S. R. Kim, D. Kim, J. O. Kim, M. A. Park, S. I. Kitamura, H. Y. Kim, D. H. Kim, H. J. Han, S. J. Jung, and M. J. Oh. 2009. An outbreak of VHSV (viral hemorrhagic septicemia virus) infection in farmed olive flounder *Paralichthys olivaceus* in Korea. *Aquaculture*. 296:165-168.
<https://doi.org/10.1016/j.aquaculture.2009.07.019>.
- Kim, W., S. Oh, and M. Oh. 2013. Susceptibility of marine medaka *Oryzias dancena* to fish pathogenic viruses. *Journal of Fish Pathology* 26(3):283-287. <https://doi.org/10.7847/JFP.2013.26.3.283>.
- King, J. A., M. Snow, D. A. Smail, and R. S. Raynard. 2001. Distribution of viral haemorrhagic septicaemia virus in wild fish species of the North Sea, north east Atlantic Ocean and Irish Sea. *Diseases of Aquatic Organisms* 47:81-86. <https://doi.org/10.3354/dao047081>.
- Kocan, R. M., P. K. Hershberger, N. E. Elder, and J. R. Winton. 2001. Epidemiology of viral hemorrhagic septicemia among juvenile Pacific herring and Pacific sand lances in Puget Sound, Washington. *Journal of Aquatic Animal Health* 13:77-85. [https://doi.org/10.1577/1548-8667\(2001\)013<0077:EOVHSA>2.0.CO;2](https://doi.org/10.1577/1548-8667(2001)013<0077:EOVHSA>2.0.CO;2).
- Lee, W., H. Yun, S. Kim, S. Jung, and M. Oh. 2007. Detection of viral hemorrhagic septicemia virus (VHSV) from marine fish in the south western coastal area and East China Sea. *Journal of Fish Pathology* 20:201-209.
- Lopez-Vazquez, C., R. S. Raynard, N. Bain, M. Snow, I. Bandin, and C. P. Dopazo. 2006. Genotyping of

- marine viral haemorrhagic septicaemia virus isolated from the Flemish Cap by nucleotide sequence analysis and restriction fragment length polymorphism patterns. *Diseases of Aquatic Organisms* 73:23-31. <https://doi.org/10.3354/dao073023>.
- Lorenzen, N., N. J. Olesen, and P. E. Vestergård Jorgensen. 1988. Production and characterization of monoclonal antibodies to four Egtved virus structural proteins. *Diseases of Aquatic Organisms* 4:35-42. <https://doi.org/10.3354/dao004035>.
- Lorenzen E., B. Carstensen, and N.J. Olesen. 1999. Inter-laboratory comparison of cell lines for susceptibility to three viruses: VHSV, IHNV and IPNV. *Diseases of Aquatic Organisms* 37:81-88. <https://doi.org/10.3354/dao037081>.
- Lovy, J., N. L. Lewis, P. K. Hershberger, W. Bennett, T. R. Meyers, and K. A. Garver. 2012. Viral tropism and pathology associated with viral hemorrhagic septicemia in larval and juvenile Pacific herring. *Veterinary Microbiology* 161(1-2):66-76. <https://doi.org/10.1016/j.vetmic.2012.07.020>.
- Lovy, J., P. Piesik, P. K. Hershberger, and K. A. Garver. 2013. Experimental infection studies demonstrating Atlantic salmon as a host and reservoir of viral hemorrhagic septicemia virus type IVa with insights into pathology and host immunity. *Veterinary Microbiology* 166(1-2):91-101. <https://doi.org/10.1016/j.vetmic.2013.05.019>.
- Lumsden, J. S., B. Morrison, C. Yason, S. Russell, K. Young, A. Yazdanpanah, P. Huber, L. Al-Hussiney, D. Stone, and K. Way. 2007. Mortality event in freshwater drum *Aplodinotus grunniens* from Lake Ontario, Canada, associated with viral haemorrhagic septicemia virus, Type IV. *Diseases of Aquatic Organisms* 76:99-111. <https://doi.org/10.3354/dao076099>.
- Marty, G. D., E. F. Freiberg, T. R. Meyers, J. Wilcock, T. B. Farver, and D. E. Hinton. 1998. Viral hemorrhagic septicemia virus, *Ichthyophonus hoferi*, and other causes of morbidity in Pacific herring *Clupea pallasii* spawning in Prince William Sound, Alaska, USA. *Diseases of Aquatic Organisms* 32:15-40. <https://doi.org/10.3354/dao032015>.
- Marty, G. D., T. J. Quinn II, G. Carpenter, T. R. Meyers, and N. H. Willits. 2003. Role of disease in abundance of a Pacific herring (*Clupea pallasii*) population. *Canadian Journal of Fisheries and Aquatic Sciences* 60:1258-1265. <https://doi.org/10.1139/f03-109>.
- McAllister, P. E., and W. B. Schill. 1986. Immunoblot assay: a rapid and sensitive method for identification of salmonid fish viruses. *Journal of Wildlife Diseases* 22:468-474. <https://doi.org/10.7589/0090-3558-22.4.468>.
- McAllister, P. E., and W. J. Owens. 1987. Identification of the three serotypes of viral hemorrhagic septicemia virus by immunoblot assay using antiserum to serotype F1. *Bulletin of the European Association of Fish Pathologists* 7:90-92.
- Meier, W., and Jørgensen, P. E. V. 1979. Egtved virus: Characteristics of a virus strain isolated from pike fry (*Esox lucius* L.). *Nordisk Veterinærmedicin* 31:484-485.
- Meier, W., and T. Wahli. 1988. Viral hemorrhagic septicaemia (VHS) in grayling (*Thymallus thymallus* L.). *Journal of Fish Diseases* 11:481-487. <https://doi.org/10.1111/j.1365-2761.1988.tb00747.x>.
- Meier, W., M. Schmitt, and T. Wahli. 1994. Viral hemorrhagic septicemia (VHS) of nonsalmonids. *Annual Review of Fish Diseases* 4:359-373. [https://doi.org/10.1016/0959-8030\(94\)90035-3](https://doi.org/10.1016/0959-8030(94)90035-3).

- Meyers, T. R., J. Sullivan, E. Emmenegger, J. Follett, S. Short, W. N. Batts, and J. R. Winton. 1992. Identification of viral hemorrhagic septicemia virus isolated from Pacific cod *Gadus macrocephalus* in Prince William Sound, Alaska, USA. *Diseases of Aquatic Organisms* 12:167-175. <https://doi.org/10.3354/dao012167>.
- Meyers, T. R., S. Short, K. Lipson, W. N. Batts, J. R. Winton, J. Wilcock, and E. Brown. 1994. Association of viral hemorrhagic septicemia virus with epizootic hemorrhages of the skin in Pacific herring *Clupea harengus pallasii* from Prince William Sound and Kodiak Island, Alaska, USA. *Diseases of Aquatic Organisms* 19:27-37. <https://doi.org/10.3354/dao019027>.
- Meyers, T. R., and J. R. Winton. 1995. Viral hemorrhagic septicemia virus in North America. *Annual Review of Fish Diseases* 5:3-24. [https://doi.org/10.1016/0959-8030\(95\)00002-X](https://doi.org/10.1016/0959-8030(95)00002-X).
- Meyers, T. R., S. Short, and K. Lipson. 1999. Isolation of the North American strain of viral hemorrhagic septicemia virus (VHSV) associated with epizootic mortality in two new host species of Alaskan marine fish. *Diseases of Aquatic Organisms* 38:81-86. <https://doi.org/10.3354/dao038081>.
- Millard, E. V., and M. Faisal. 2012a. Development of neutralizing antibody responses in muskellunge, *Esox masquinongy* (Mitchill), experimentally exposed to viral haemorrhagic septicaemia virus (genotype IVb). *Journal of Fish Diseases* 35(1):11-18. <https://doi.org/10.1111/j.1365-2761.2011.01318.x>.
- Millard, E. V., and M. Faisal. 2012b. Heterogeneity in levels of serum neutralizing antibodies against viral hemorrhagic septicemia virus genotype IVb among fish species in Lake St. Clair, Michigan, USA. *Journal of Wildlife Diseases* 48:405-415. <https://doi.org/10.7589/0090-3558-48.2.405>.
- Millard, E. V., T. O. Brenden, S. E. LaPatra, S. Marcquenski, and M. Faisal. 2014. Detection of viral hemorrhagic septicemia virus-IVb antibodies in sera of muskellunge *Esox Masquinongy* using competitive ELISA. *Diseases of Aquatic Organisms* 108(3):187-99. <https://doi.org/10.3354/dao02712>.
- Mortensen, H. F., O. E. Heuer, N. Lorenzen, L. Otte, and N. J. Olesen. 1999. Isolation of viral haemorrhagic septicaemia virus (VHSV) from wild marine fish species in the Baltic Sea, Kattegat, Skagerrak and the North Sea. *Virus Research* 63:95-106. [https://doi.org/10.1016/S0168-1702\(99\)00062-3](https://doi.org/10.1016/S0168-1702(99)00062-3).
- Mourton, C., B. Romestand, P. de Kinkelin, J. Jeffroy, R. Le Gouvello, and B. Pau. 1992. Highly sensitive immunoassay for direct diagnosis of viral hemorrhagic septicemia which uses antinucleocapsid monoclonal antibodies. *Journal of Clinical Microbiology* 30:2338-2345. <https://doi.org/10.1128/JCM.30.9.2338-2345>.
- Munro, E. S., R. E. McIntosh, S. J. Weir, P. A. Noguera, J. M. Sandilands, I. Matejusova, A. S. Mayes, and R. Smith. 2015. A mortality event in wrasse species (Labridae) associated with the presence of viral haemorrhagic septicaemia virus. *Journal of Fish Diseases* 38:335-341. <https://doi.org/10.1111/jfd.12237>.
- Neukirch, M. 1986. Demonstration of persistent viral haemorrhagic septicaemia (VHS) virus in rainbow trout after experimental waterborne infection. *Journal of Veterinary Medicine, Series B* 33(1-10):471-76. <https://doi.org/10.1111/j.1439-0450.1986.tb00058.x>.

- Nishizawa, T., H. Iida, R. Takano, T. Isshiki, K. Nakajima, and K. Muroga. 2002. Genetic relatedness among Japanese, American and European isolates of viral hemorrhagic septicemia virus (VHSV) based on partial G and P genes. *Diseases of Aquatic Organisms* 48:143-148. <https://doi.org/10.3354/dao048143>.
- Nishizawa, T., H. Savas, H. Isidan, C. Ustundag, H. Iwamoto, and M. Yoshimizu. 2006. Genotyping and pathogenicity of viral hemorrhagic septicemia virus from free-living turbot (*Psetta maxima*) in a Turkish coastal area of the Black Sea. *Applied and Environmental Microbiology* 72:2373-2378. <https://doi.org/10.1128/AEM.72.4.2373-2378.2006>.
- Ogut, H., and C. Altuntas. 2011. Virulence of viral haemorrhagic septicaemia virus (VHSV) genotype Ie on fry of three trout species: black sea trout (*Salmo trutta labrax*), rainbow trout (*Oncorhynchus mykiss*) and brook trout (*Salvelinus fontinalis*). *Bulletin of the European Association of Fish Pathologists* 31(4):139-146.
- Ogut, H., and C. Altuntas. 2014a. Survey of viral haemorrhagic septicaemia virus in wildfishes in the southeastern Black Sea. *Diseases of Aquatic Organisms* 109:99-106. <https://doi.org/10.3354/dao02728>.
- Ogut, H., and C. Altuntas. 2014b. A survey of viral haemorrhagic septicaemia virus in cultured sea bass and its virulence on juveniles of sea bass, *Dicentrarchus labrax* (Actinopterygii: Perciformes: Moronidae) and gilthead sea bream, *Sparus aurata* (Sparidae). *Acta Ichthyologica et Piscatoria* 44:9-14. <https://doi.org/10.3750/AIP2014.44.1.02>.
- Olesen, N. J., and P. E. Jorgensen. 1986. Detection of neutralizing antibody to Egtved virus in rainbow trout (*Salmo gairdneri*) by plaque neutralization test with complement addition. *Journal of Applied Ichthyology* 2:33-41. <https://doi.org/10.1111/j.1439-0426.1986.tb00427.x>.
- Olesen, N. J., and P. E. Jorgensen. 1991. Rapid detection of viral haemorrhagic septicaemia virus in fish by ELISA. *Journal of Applied Ichthyology* 7:183-186. <https://doi.org/10.1111/j.1439-0426.1991.tb00525.x>.
- Olivier, G. 2002. Disease interactions between wild and cultured fish - perspectives from the American Northeast (Atlantic Provinces). *Bulletin of the European Association of Fish Pathologists* 22:102-109.
- OIE, World Organization for Animal Health. 2019. 2.3.10. Viral Haemorrhagic Septicaemia. *Manual of Diagnostic Tests for Aquatic Animals*.
- Pascoli, F., F. Bilò, F. N. Marzano, F. Borghesan, M. Mancin, A. Manfrin, and A. Toffan. 2015. Susceptibility of genotyped marble trout *Salmo marmoratus* (Cuvier, 1829) strains to experimental challenge with European viral hemorrhagic septicemia virus (VHSV) and infectious hematopoietic necrosis virus (IHNV). *Aquaculture* 435:152-156. <https://doi.org/10.1016/j.aquaculture.2014.09.038>.
- Phelps, N. B. D., A. E. Goodwin, E. Marecaux, and S. M. Goyal. 2013. Comparison of treatments to inactivate viral hemorrhagic septicemia virus (VHSV-IVb) in frozen baitfish. *Diseases of Aquatic Organisms* 102(3):211-16. <https://doi.org/10.3354/dao02549>.
- Pierce, L. R., and C. A. Stepien. 2012. Evolution and biogeography of an emerging quasispecies: Diversity patterns of the fish Viral Hemorrhagic Septicemia virus (VHSV). *Molecular*

- Phylogenetics and Evolution 63(2):327-41. <https://doi.org/10.1016/j.ympev.2011.12.024>.
- Raja-Halli, M., T. K. Vehmas, E. Rimaila-Pärnänen, S. Sainmaa, H. F. Skall, N. J. Olesen, and H. Tapiovaara. 2006. Viral haemorrhagic septicaemia (VHS) outbreaks in Finnish rainbow trout farms. *Diseases of Aquatic Organisms* 72(3):201-11. <https://doi.org/10.3354/dao072201>.
- Sandlund, N., B. Gjerset, Ø. Bergh, I. Modahl, N. J. Olesen, and R. Johansen. 2014. Screening for viral hemorrhagic septicemia virus in marine fish along the Norwegian coastal line. *PLoS ONE* 9(9): e108529. <https://doi.org/10.1371/journal.pone.0108529>.
- Standish, I., and M. Faisal. 2017. A recombinant viral hemorrhagic septicemia virus genotype IVb glycoprotein produced in cabbage looper larvae *Trichoplusia ni* elicits antibody response and protection in muskellunge. *Journal of Aquatic Animal Health* 29(2):105-111. <https://doi.org/10.1080/08997659.2017.1307288>.
- Standish, I. F., E. V. Millard, T. O. Brenden, and M. Faisal. 2016. A DNA vaccine encoding the viral hemorrhagic septicemia virus genotype IVb glycoprotein confers protection in muskellunge (*Esox masquinongy*), rainbow trout (*Oncorhynchus mykiss*), brown trout (*Salmo trutta*), and lake trout (*Salvelinus namaycush*). *Virology Journal* 13(1):203. <https://doi.org/10.1186/s12985-016-0662-8>.
- Ross, K., U. McCarthy, P. J. Huntly, B. P. Wood, E. Stuart, E. I. Rough, D. A. Smail, and D. W. Bruno. 1994. An outbreak of viral haemorrhagic septicaemia (VHS) in turbot (*Scophthalmus maximus*) in Scotland. *Bulletin of the European Association of Fish Pathologists* 14:213-214.
- Schlottfeldt, H. J., W. Ahne, P. E. V. Jørgensen, and W. Glende. 1991. Occurrence of viral haemorrhagic septicaemia in turbot (*Scophthalmus maximus*) - a natural outbreak. *Bulletin of the European Association of Fish Pathologists* 11:105-107.
- Schütze, H., E. Mundt, and T. C. Mettenleiter. 1999. Complete genomic sequence of viral hemorrhagic septicemia virus, a fish rhabdovirus. *Virus Genes* 19(1):59-65. <https://doi.org/10.1023/a:1008140707132>.
- Skall, H. F., N. J. Olesen, and S. Møllergaard. 2005a. Prevalence of viral haemorrhagic septicaemia virus in Danish marine fishes and its occurrence in new host species. *Diseases of Aquatic Organisms* 66:145-152. <https://doi.org/10.3354/dao066145>.
- Skall, H. F., N. J. Olesen, and S. Møllergaard. 2005b. Viral hemorrhagic septicaemia virus in marine fish and its implications for fish farming – a review. *Journal of Fish Diseases* 28:509-529. <https://doi.org/10.1111/j.1365-2761.2005.00654.x>.
- Smail, D. A. 1999. Viral haemorrhagic septicaemia. Pages 123-147 in P. T. K. Woo, and D. W. Bruno, editors. *Fish Diseases and Disorders, Volume 3: Viral, Bacterial and Fungal Infections*. CAB International, New York, New York.
- Smail, D. A. 2000. Isolation and identification of viral haemorrhagic septicaemia (VHS) viruses from cod *Gadus morhua* with the ulcer syndrome and from haddock *Melanogrammus aeglefinus* having skin haemorrhages in the North Sea. *Diseases of Aquatic Organisms* 41:231-235. <https://doi.org/10.3354/dao041231>.
- Snow, M., C. O. Cunningham, W. T. Melvin, and G. Kurath. 1999. Analysis of the nucleoprotein gene identifies distinct lineages of viral haemorrhagic septicaemia virus within the European marine

- environment. *Virus Research* 63:35-44. [https://doi.org/10.1016/s0168-1702\(99\)00056-8](https://doi.org/10.1016/s0168-1702(99)00056-8).
- Snow, M., N. Bain, J. Black, V. Taupin, C. O. Cunningham, J. A. King, H. F. Skall, and R. S. Raynard. 2004. Genetic population structure of marine viral haemorrhagic septicaemia virus (VHSV). *Diseases of Aquatic Organisms* 61:11-21. <https://doi.org/10.3354/dao061011>.
- Stone, D. M., K. Way, and P. F. Dixon. 1997. Nucleotide sequence of the glycoprotein gene of viral haemorrhagic septicaemia (VHS) viruses from different geographical areas: a link between VHS in farmed fish species and viruses isolated from North Sea cod (*Gadus morhua* L.). *Journal of General Virology* 78:1319-1326. <https://doi.org/10.1099/0022-1317-78-6-1319>.
- Studer, J., and D. A. Janies. 2011. Global spread and evolution of viral haemorrhagic septicaemia virus. *Journal of Fish Diseases* 34(10):741-47. <https://doi.org/10.1111/j.1365-2761.2011.01290.x>.
- Takano, R., T. Nishizawa, M. Arimoto, and K. Muroga. 2000. Isolation of viral haemorrhagic septicaemia virus (VHSV) from wild Japanese flounder, *Paralichthys olivaceus*. *Bulletin of the European Association of Fish Pathologists* 20:186-192.
- Takano, R., K. Mori, T. Nishizawa, M. Arimoto, and K. Muroga. 2001. Isolation of viruses from wild Japanese flounder, *Paralichthys olivaceus*. *Fish Pathology* 36:153-160. <https://doi.org/10.3147/jsfp.36.153>.
- Thiéry, R., C. de Boissésou, J. Jeffroy, J. Castric, P. de Kinkelin, and A. Benmansour. 2002. Phylogenetic analysis of viral haemorrhagic septicaemia virus (VHSV) isolates from France (1971-1999). *Diseases of Aquatic Organisms* 52:29-37. <https://doi.org/10.3354/dao052029>.
- Thompson, T. M., W. N. Batts, M. Faisal, P. Bowser, J. W. Casey, K. Phillips, K. A. Garver, J. Winton, and G. Kurath. 2011. Emergence of viral hemorrhagic septicemia virus in the North American Great Lakes region is associated with low genetic diversity. *Diseases of Aquatic Organisms* 96:29-43. <https://doi.org/10.3354/dao02362>.
- Traxler, G., D. Kieser, and T. P. T. Evelyn. 1995. Isolation of North American strain of VHS virus from farmed Atlantic salmon. *in* L. Margolis, editor. *Aquaculture Update No. 72*. Aquaculture Division, Pacific Biological Station, Nanaimo, BC.
- USDA-APHIS (US Department of Agriculture – Animal Plant Health Inspection Service). 2008. Regulated species susceptible to VHSV. Online at: http://www.aphis.usda.gov/animal_health/animal_dis_spec/aquaculture/downloads/vhs_regulated_spp.pdf.
- USGS (United States Geological Survey). 2007. Detection of viral hemorrhagic septicemia virus. USGS FS 2007-3055. US Department of the Interior, US Geological Survey. Online at: <https://pubs.usgs.gov/fs/2007/3055/fs20073055.pdf>.
- Walker, P. J., K. R. Blasdel, C. H. Calisher, R. G. Dietzgen, H. Kondo, G. Kurath, B. Longdon, D. M. Stone, R. B. Tesh, N. Tordo, N. Vasilakis, A. E. Whitfield, and ICTV Report Consortium. 2018. ICTV Virus Taxonomy Profile: *Rhabdoviridae*. *Journal of General Virology* 99:447-448. <https://doi.org/10.1099/jgv.0.001020>.
- Wallace, I. S., K. Donald, L. A. Munro, W. Murray, C. C. Pert, H. Stagg, M. Hall, and N. Bain. 2015. A survey of wild marine fish identifies a potential origin of an outbreak of viral haemorrhagic

- septicaemia in wrasse, *Labridae*, used as cleaner fish on marine Atlantic salmon, *Salmo salar* L., farms. *Journal of Fish Diseases* 38:515-521. <https://doi.org/10.1111/jfd.12259>.
- Warg, J. V., T. Clement, E. R. Cornwell, A. Cruz, R. G. Getchell, C. Giray, A. E. Goodwin, G.H. Groocock, M. Faisal, R. Kim, G. E. Merry, N. B. Phelps, M. M. Reising, I. Standish, Y. Zhang, and K. Toohey-Kurth. 2014a. Detection and surveillance of viral hemorrhagic septicemia virus using real-time RT-PCR. I. Initial comparison of four protocols. *Diseases of Aquatic Organisms* 111(1):1-13. <https://doi.org/10.3354/dao02753>.
- Warg, J. V., T. Clement, E. R. Cornwell, A. Cruz, R. G. Getchell, C. Giray, A. E. Goodwin, G.H. Groocock, M. Faisal, R. Kim, G. E. Merry, N. B. Phelps, M. M. Reising, I. Standish, Y. Zhang, and K. Toohey-Kurth. 2014b. Detection and surveillance of viral hemorrhagic septicemia virus using real-time RT-PCR. II. Diagnostic evaluation of two protocols. *Diseases of Aquatic Organisms* 111(1):15-22. <https://doi.org/10.3354/dao02758>.
- Watanabe, L., R. Pakingking Jr., H. Iida, T. Nishizawa, Y. Iida, M. Arimoto, and K. Muroga. 2002. Isolation of aquabirnavirus and viral hemorrhagic septicemia virus (VHSV) from wild marine fishes. *Fish Pathology* 37:189-191. <https://doi.org/10.3147/jsfp.37.189>.
- Way, K., and P. E. Dixon. 1988. Rapid detection of VHS and IHN viruses by the enzyme-linked immunosorbent assay (ELISA). *Journal of Applied Ichthyology* 4:182-189. <https://doi.org/10.1111/j.1439-0426.1988.tb00560.x>.
- Weeks, C., R. Kim, M. Wolgamod, G. Whelan, and M. Faisal, 2011. Experimental infection studies demonstrate the high susceptibility of the salmonid, lake herring, *Coregonus Artedi* (Le Sueur), to the Great Lakes strain of viral haemorrhagic septicaemia virus (Genotype IVb). *Journal of Fish Diseases*. 34(11):887-891. <https://doi.org/10.1111/j.1365-2761.2011.01301.x>.
- Winton, J. R., W. N. Batts, R. Deering, R. Brunson, K. Hopper, T. Nishizawa, and C. Stehr. 1991. Characteristics of the first North American isolates of viral hemorrhagic septicemia virus. Pages 43-50 in *Proceedings of the Second International Symposium on Viruses of Lower Vertebrates*, July 29-31. Corvallis, Oregon.
- Winton, J. R., and K. Einer-Jensen. 2002. Molecular diagnosis of infectious hematopoietic necrosis and viral hemorrhagic septicemia. Pages 49-79 in C. Cunningham, editor. *Molecular Diagnosis of Salmonid Diseases*. Kluwer, Dordrecht.
- Wolf, K. 1988. *Fish viruses and fish viral diseases*. Cornell University Press, Ithaca, NY. 476 pp.